



# Pediatric low-grade gliomas: How modern biology reshapes the clinical field



Guillaume Bergthold<sup>a,1</sup>, Pratiti Bandopadhyay<sup>a,e,f,1</sup>, Wenya Linda Bi<sup>a</sup>, Lori Ramkissoon<sup>c,d</sup>, Charles Stiles<sup>a</sup>, Rosalind A. Segal<sup>a,g</sup>, Rameen Beroukhim<sup>a</sup>, Keith L. Ligon<sup>c,d</sup>, Jacques Grill<sup>b</sup>, Mark W. Kieran<sup>e,f,\*</sup>

<sup>a</sup> Department of Cancer Biology, Dana–Farber Cancer Institute, Boston, MA, USA

<sup>b</sup> Département de Cancerologie de l'enfant et de l'adolescent, Gustave Roussy and Unité Mixte de Recherche 8203 du Centre National de la Recherche Scientifique, Université Paris-Sud, Villejuif, France

<sup>c</sup> Department of Pathology, Brigham and Women's Hospital, Boston, MA, USA

<sup>d</sup> Center for Molecular Oncologic Pathology, Dana–Farber Cancer Institute, Boston, MA, USA

<sup>e</sup> Division of Pediatric Hematology and Oncology, Dana–Farber Cancer Institute, Boston, MA, USA

<sup>f</sup> Boston Children's Hospital, Boston, MA, USA

<sup>g</sup> Department of Neurobiology, Harvard Medical School, Boston, MA, USA

## ARTICLE INFO

### Article history:

Received 24 January 2014

Accepted 20 February 2014

Available online 28 February 2014

### Keywords:

Pediatric

Low-grade glioma

Genetics

BRAF

## ABSTRACT

Low-grade gliomas represent the most frequent brain tumors arising during childhood. They are characterized by a broad and heterogeneous group of tumors that are currently classified by the WHO according to their morphological appearance. Here we review the clinical features of these tumors, current therapeutic strategies and the recent discovery of genomic alterations characteristic to these tumors. We further explore how these recent biological findings stand to transform the treatment for these tumors and impact the diagnostic criteria for pediatric low-grade gliomas.

© 2014 Elsevier B.V. All rights reserved.

## 1. Introduction

Low-grade gliomas (LGGs) are the most common brain tumor of childhood accounting for 35% of all pediatric central nervous system tumors [1,2]. Pediatric LGGs (PLGGs), classified as World Health Organization (WHO) grade I or II [3] represent a heterogeneous group of tumors. PLGGs are classified according to the cellular aspect of the most important constitutive cell type, including astrocytic, oligodendroglial, mixed oligoastrocytic, neuronal, or mixed glioneuronal morphology (Table 1). Although this classification aims to encompass every tumor, a significant number of tumors do not meet the typical criteria for WHO categories or have overlapping histology for multiple categories. In clinical practice, these tumors are often given non-categorical diagnoses with varied and confusing terminology. As such the category of 'low grade glioma, non-otherwise specified' (LGG-NOS) has been formally utilized by several groups including ours as a clinical and research diagnosis for these histologically difficult to classify tumors.

Despite having a similar histological appearance to adult LGG, PLGGs have a distinct and more favorable course and should be considered a different disease entity. Indeed, the majority of children diagnosed with PLGGs are long-term survivors well into adulthood (Bandopadhyay et al., in press, Pediatric Blood and Cancer 2014), imploring treatment strategies that minimize long-term morbidities [4,5]. Therefore, it is crucial to understand the biology of PLGGs to allow the development of targeted therapies with less toxicity.

The explosion of novel technologies and multi-platform integrative genomics in recent years has yielded new insights into the oncogenesis of PLGGs. These findings not only bring a paradigm shift to the traditional histological classification of PLGGs but also reveal new therapeutic targets.

In this review, we highlight the biologic complexity of PLGGs, present current diagnostic and management dilemmas, and propose the natural evolution and augmentation of microscopic histological diagnoses with modern genomic profiles. Increased understanding of the molecular identity of these tumors will help drive the development of target-driven therapies.

## 2. Histopathologic classification

The WHO classifies low-grade gliomas according to their morphological features [3]. Tumors that do not meet the typical criteria of any single category are commonly labeled LGG-NOS for 'not-otherwise

\* Corresponding author: Mark W. Kieran, MD, PhD Pediatric Neuro-Oncology, Dana–Farber Cancer Institute and Boston Children's Hospital 450 Brookline Avenue, Rm D-3154, Boston, MA 02215, USA. Tel.: +1 617 632 4907; fax: +1 617 632 4897.

E-mail address: [mark\\_kieran@dfci.harvard.edu](mailto:mark_kieran@dfci.harvard.edu) (M.W. Kieran).

<sup>1</sup> Contributed equally to the work.

**Table 1**

Major different subtypes of pediatric low-grade gliomas according to the latest WHO classification.

|                                                           | Grade<br>(WHO) |
|-----------------------------------------------------------|----------------|
| <i>Astrocytic tumors</i>                                  |                |
| Pilocytic astrocytoma (PA)                                | I              |
| Pilomyxoid astrocytoma (PMA)                              | II             |
| Diffuse astrocytoma (DA)                                  | II             |
| Pleomorphic xanthoastrocytoma (PXA)                       | II             |
| <i>Oligodendroglial oligoastrocytic tumors</i>            |                |
| Oligodendroglioma (OD)                                    | II             |
| Oligoastrocytoma (OA)                                     | II             |
| <i>Neuronal, mixed neuro-glial neuroepithelial tumors</i> |                |
| Ganglioglioma (GG)                                        | I              |
| Desmoplastic infantile tumors                             | I              |
| Dysembryoplastic neuroepithelial tumor (DNT)              | I              |
| Angiocentric glioma (AG)                                  | I              |

specified', which comprise more than a third of all PLGGs [6]. This sometimes results from small biopsy samples that lack sufficient material on which to assign a WHO grade, and at other times, as a result of pathologic features that do not fit any one category. PLGGs typically have a low proliferative index, with MIB-1 scores between 0.1 and 10% [7–11]. This index is often higher in younger children where MIB-1 index higher than 10% can be seen in true PLGGs. However, correlation to either overall or progression-free survival in most studies has been variable and it remains unclear as to whether there is any prognostic significance [7,12–20].

Grade I pilocytic astrocytomas (PAs) are classically characterized by the presence of Rosenthal fibers, biphasic architecture, vascular proliferation, and eosinophilic granular bodies [3]. Eosinophilic granular bodies are often located near cystic areas and may be implicated in cyst formation [21]. Less commonly, PAs contain regions of calcification [22]. Useful positive immunohistochemical markers include oligodendroglial markers OLIG2, myelin basic protein (MBP), platelet-derived growth factor (PDGF) [23–26] as well as the astrocytic marker Glial Fibrillary Acid Protein (GFAP), which is also considered a stem cell marker [27,28]. Gangliogliomas (GGs) are also grade I, and are characterized by perivascular chronic inflammation, granular bodies, binucleated neurons, calcification, and cystic degeneration [29]. DNTs and AGs are recently described subtypes also defined as grade I tumors. Dysembryoplastic neuroepithelial tumors (DNTs) include a specific entity characterized by GFAP-negative oligodendroglia-like cells and floating neurons with a mucinous eosinophilic background [30]. Angiocentric gliomas (AGs), initially described by Tubiana et al., also named angiocentric neuroepithelial tumors (ANET), encompass classically fusiform and bipolar astrocytic cells which stain positively for GFAP and S-100 arranged around blood vessels creating palisade-like structures [31,32]. Microcalcifications are infrequently present.

WHO grade II lesions include diffuse astrocytomas (DAs), pilomyxoid astrocytoma (PMAs), pleomorphic xanthoastrocytoma (PXAs), and oligodendroglial tumors. DAs are characterized by the presence of nuclear atypia, a low mitotic rate, and the absence of vascular proliferation or palisading necrosis. PMAs are characterized by astrocytic pleomorphism, significant cellular atypia, and multinucleated giant cells with intracellular lipid accumulation. PXAs consist of pleomorphic and lipidized cells and tend to follow a more aggressive course with an increased frequency of leptomeningeal disease [33,34]. Oligodendroglial tumors contain monomorphic cells with uniform round nuclei and perinuclear halos, microcalcifications and network of capillaries.

While the WHO classification remains the standard of care in clinical practice for determining management and prognosis, the use of histopathological classification alone has significant limitations in PLGG.

In this group of diseases the criteria are naturally limited by the overlap in histologic and clinical features in patients, inter-observer

diagnostic variability, and the intrinsic challenge of tumor heterogeneity. As such the current approach provides little information on prognosis and treatment recommendations for individual patients. A more effective and predictive approach integrating pathology and molecular data emerging from recent genomic profiling is greatly needed. Such an integrative classification system based on the molecular signature of individual tumors is likely to be more accurate and reproducible in guiding diagnostic, prognostic, and management decisions.

### 3. Epidemiology

Brain tumors represent the most common solid tumor of childhood, of which PLGGs are the most frequent [35]. The annual incidence of PLGGs is 2.1 per 100,000 persons in the United States [36,37], accounting for 1600 new diagnosis each year. The relative incidence of each LGG histological subtype varies with age, with clear differences in distribution between pediatric and adult LGGs (Fig. 1). PAs most frequently develop during childhood and are extremely rare in adults. They represent the most common PLGG, accounting for 15% of all pediatric brain tumors [1,6,38–40] (Fig. 2). DAs, oligodendrogliomas and oligoastrocytomas are more common in adults but extremely rare in children, representing less than 5% of PLGG [10,6,27–29]. Similarly, neuronal and mixed glial-neuronal tumors occur more commonly in the pediatric population. Table 2 summarizes the frequency of the major PLGG subtypes reported in recent epidemiologic studies [6,38,39,41–43].

In addition to the defined groups of tumors, LGG-NOS tumors represent the second most prevalent diagnosis and have been reported to account for at least 17% of all PLGGs [6]. This is despite the fact that in most historical studies and governmental databases, this category is not included. This highlights the increasing need for integration of histology with molecular data to improve categorization of PLGG tumors.

Although PLGG tumors can occur anywhere throughout the CNS, different subtypes demonstrate predilection for specific sites within the brain or the spine [44]. Pediatric DAs, AGs, PXAs and oligodendrogliomas are most frequently supratentorial [45–48], GGs occur most frequently within the temporal lobes [17,18,49] while PAs tend to localize to the cerebellum or the brainstem [50]. A small fraction of PLGG can arise in the optical pathway as well as in the diencephalic/hypothalamic region; the incidence of those tumors is significantly higher in patients with neurofibromatosis type 1 (NF1). Five percent of all PLGG primary tumors



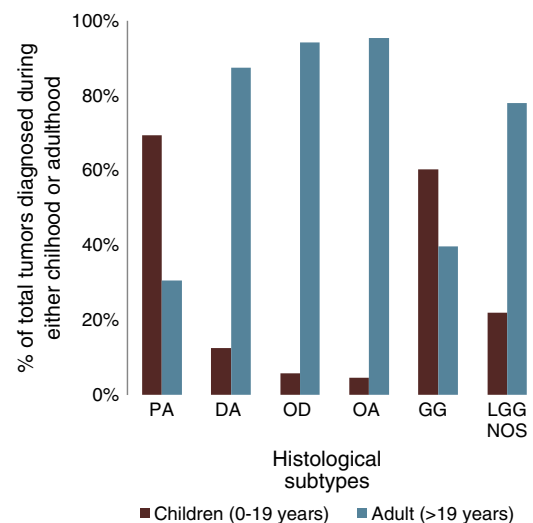

**Fig. 1.** Comparison of the distribution of histological subtypes developing during childhood (0–19 years) and adulthood, according to the CBTRUS Statistical Report, 2012.

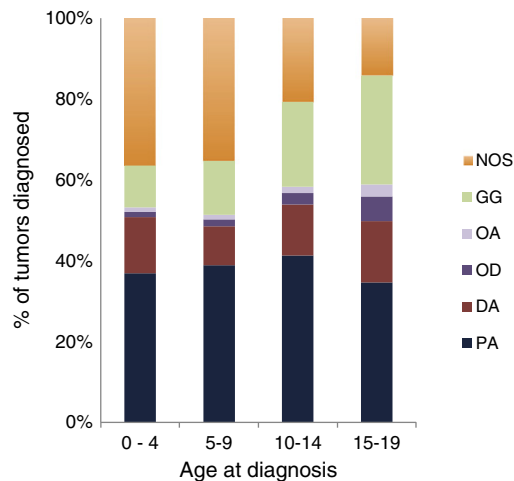

Fig. 2. Distribution of PLGGs histological subtypes during 4 stages of development, according to the CBTRUS Statistical Report, 2012.

are located in the spine and these are most frequently PAs [51]. PLGG can also develop in the cervicomedullary region [52] as well as in the tectum.

#### 4. Genetic predisposition syndromes

Initial insight into the molecular characteristics of PLGGs was derived from the subset of non-sporadic tumors associated with genetic syndromes. Among these, the most frequent association is with NF1, also known as von Recklinghausen disease. PAs and DAs are the most common subtypes associated with NF1 [53] and most commonly involve the optic pathway and hypothalamus [54–56]. NF1 is characterized by a germline mutation of *neurofibromin 1* (*NF1*), located on chromosome 17q, which results in activation of the RAS/MAPK signaling pathway. Importantly, only 30% of the tumors become symptomatic and require treatment, which suggests a unique biology underlying these tumors [57,58].

Tuberous sclerosis (TS) is another neuro-cutaneous disorder with increased predilection for LGG, with brain tumors found in 5–14% of patients [59]. The most frequent brain tumor associated with TS is sub-ependymal giant cell astrocytoma (SEGA) [60]. TS is caused by mutations in two tumor suppressor genes, *TSC1* (hamartin, on chromosome 9q34) and *TSC2* (tuberin, on chromosome 16p13) [61]. These genes are part of the Rheb–mTOR pathways that function in regulation of cell proliferation.

These genetic syndromes contributed to our understanding of the importance of the Ras/mTOR pathway in the oncogenesis of PLGGs. Additional findings from recent genomic studies have added further insights into the vital role of this pathway in the pathogenesis of PLGGs.

#### 5. Clinical presentation

The clinical presentation of PLGGs is dictated by their location. Tumors in the posterior fossa typically present with acute signs and symptoms of elevated intracranial pressure secondary to obstructive hydrocephalus, as well as cerebellar signs [62], whereas LGGs of the optic pathway impair vision. PLGGs affecting the cerebral cortex typically present with focal neurological manifestations such as seizures or behavioral changes. Seizures are particularly associated with temporal, frontal, or parietal localization and oligodendrogliomas, GG, DNT or AG subtypes [63–67]. Tumors involving the hypothalamus manifest with endocrinopathies or the diencephalic syndrome [68–70]. Tectal gliomas are often associated to hydrocephalus due to their expansion to the periaqueductal space. Compared to sporadic PLGGs, the clinical spectrum of NF1-related PLGGs diverges. NF1 patients more commonly present with multifocal tumors compared to sporadic cases [71].

PLGGs are most frequently localized at diagnosis, although they can present with disseminated disease. Leptomeningeal dissemination is reported in approximately 3–5% of children at presentation, especially in the setting of spinal cord or diencephalic/hypothalamic lesions [72–74], and may be associated with inferior overall survival compared to those who present with localized disease [75–77].

Radiological features of PLGGs are variable. These neoplasms are usually hypodense on CT compared to more malignant neoplasms. Grade I PLGGs are typically well-circumscribed tumors, with T1-hypointensity and T2-hyperintensity on MRI imaging. Following gadolinium administration, grade I astrocytomas usually demonstrate homogeneous enhancement. In contrast, grade II gliomas, especially DAs, are typically non-enhancing and may be less circumscribed [78–82]. PMAs express usually heterogeneous enhancement [82]. PLGGs are not usually associated with peri-tumoral edema or restricted diffusion on diffusion-weighted MRI sequences [83]. Magnetic resonance spectrometry (MRS), diffusion-weighted MRI (DWI) and diffusion tensor imaging (DTI) serve as useful adjuncts in further characterizing PLGGs. PET-scan and single-photon emission CT (SPECT) may also aid in the assessment of treatment efficiency and tumor recurrence. GGs typically exhibit contrast enhancement on CT scans and can have variable gadolinium enhancements on MRI – from the absence of contrast enhancement to nodular or circumferential. Similar to astrocytomas and oligodendroglioma tumors, they appear T1-hypointense and T2-hyperintense on MRIs. The contrast enhancement for oligodendroglioma tumors is variable and is related to the infiltrative aspect of the tumors with a higher gadolinium contrast enhancement in solid and non-invasive tumors. DNTs do not displace brain structures but tend to infiltrate and usually have low or no contrast enhancement. They appear as bright T2-weighted and hypointense T1 tumors with typically neither mass effect nor peritumoral edema. Their slow growth may be associated with skull deformation when located in the cortex.

#### 6. Natural history

The natural history of pediatric LGGs is distinct from that of adult LGGs. On the whole, PLGGs exhibit slow rates of growth. Thus, the majority of children are diagnosed at least six months after symptom onset [84]. PLGGs have been reported to spontaneously regress, especially in patients with NF1 [85–89], who have been reported to have superior outcomes compared to sporadic cases [90–92]. Tumors that can be completely resected often require no further therapy highlighting the importance of location on outcome. In a recent prospective population-based study of a large cohort of 639 PLGGs, the 5-year PFS (progression free survival) was 69.4% [93], which is comparable to other studies [84,94–99]. Given the fact that two thirds of NF1 patients never progress, the recurrence rate of sporadic PLGGs is near 55%, as reported in the recent COG study [100]. The most significant risk factors for progression identified on multivariate analysis were young age at diagnosis (<1 year), subtotal resection, and DA histology [99]. Due in part to a better chance of complete resection, tumors involving the optic nerve or cerebellum have better progression-free survival (PFS) compared to those involving the chiasm and hypothalamus. Even if progression occurs, children diagnosed with PLGG have an excellent overall survival long-term, as described in a recent analysis of the SEER (Surveillance Epidemiology and End Results) database showing a 20 year overall survival of 87% (Bandopadhyay et al., in press, Pediatric Blood and Cancer 2014). In contrast to adults, PLGGs are characterized by a low incidence of malignant transformation [101–103]. Importantly, adult survivors of PLGG have low glioma related mortality, suggesting a very low propensity for malignant transformation of PLGG (Bandopadhyay et al., in press, Pediatric Blood and Cancer 2014).

#### 7. Treatment strategies

Given the excellent overall survival for the majority of PLGG patients, the treatment goal is to achieve tumor control while minimizing

**Table 2**  
Overview of six epidemiological studies including PLGGs performed in various countries around the world.

|                                    | GRADE (WHO)   | WHO International Classification of Diseases | USA                                    | Germany                                        | France                                  | Denmark                         | Brazil                                                              |
|------------------------------------|---------------|----------------------------------------------|----------------------------------------|------------------------------------------------|-----------------------------------------|---------------------------------|---------------------------------------------------------------------|
| Reference                          | [41]          |                                              | [6]                                    | [39]                                           | [38]                                    | [42]                            | [43]                                                                |
| Number of total CNS tumors         | 5200          |                                              | 20,709                                 | 3268                                           | 1017                                    | 911                             | 1058                                                                |
| Type of study                      | Retrospective |                                              | Retrospective CBRUS Statistical Report | Retrospective German Childhood Cancer Registry | Prospective French Brain Tumor Database | Retrospective Multi-institution | Retrospective Single-institution Hospital das Clinicas of Sao Paulo |
| Age                                | 0–19 years    |                                              | 0–19 years                             | 1–15 years                                     | 0–19 years                              | 0–15 years                      | 0–21 years                                                          |
| Follow-up period                   | 1980–1999     |                                              | 2005–2009                              | 1990–1999                                      | 2004–2006                               | 1960–1984                       | 1974–2003                                                           |
| Frequency of tumors (%)            |               |                                              |                                        |                                                |                                         |                                 |                                                                     |
| Astrocytic tumors                  |               |                                              |                                        | 16.4                                           |                                         |                                 |                                                                     |
| PA                                 | I             | 14.8                                         | 15.5                                   |                                                | 23.1                                    | 16.5                            | 18.2                                                                |
| DA                                 | II            | 1.8                                          | 5.2                                    | NA                                             | 1                                       | 13                              | 6.2                                                                 |
| PXA                                | II            | 0.4                                          | NA                                     |                                                | 0.3                                     |                                 |                                                                     |
| Oligodendroglial tumors            |               |                                              |                                        |                                                |                                         |                                 |                                                                     |
| Oligodendroglioma                  | II            | 1.4                                          | 1.1                                    | 1.1                                            | 4                                       | 1.6                             | 0.9                                                                 |
| Oligoastrocytic tumors             |               |                                              |                                        |                                                |                                         |                                 |                                                                     |
| Oligoastrocytoma                   | II            | 0.6                                          | 0.7                                    | NA                                             | 1.1                                     | NA                              | NA                                                                  |
| Neural and mixed neuroglial tumors |               |                                              |                                        |                                                |                                         |                                 |                                                                     |
| GG                                 | I             | 2.5                                          |                                        | 3.2                                            | 4.6                                     | 2.2                             | 3.6                                                                 |
| Desmoplastic infantile astrocytoma | I             | NA                                           | 7                                      | NA                                             | 0.1                                     | NA                              | 0.3                                                                 |
| DNT                                | I             | NA                                           |                                        | NA                                             | 3.1                                     | NA                              | 1.3                                                                 |
| LGG-NOS tumors                     | I, II         | 0.1–6                                        | 11.3                                   | NA                                             | 1.8                                     | 0.4                             | NA                                                                  |

long-term tumor and treatment related morbidity [104]. Most patients require only surveillance after surgery. If progression, recurrence and/or symptoms occur, then treatment modalities including surgery, chemotherapy (including biologic therapy), or less frequently, radiation therapy are indicated.

Surgical resection remains the cornerstone of PLGG management. Patients with gross total resection of tumor typically do not need further treatment. However, gross total resection is not always achievable without significant neurological impairment for some tumor locations, such as the optic pathway, hypothalamus, diencephalon, and brainstem. In these instances, the goal of surgery is to achieve maximal resection without risking severe neurologic deficits. Even in the event of a subtotal resection, the overall survival of patients remains excellent (Bandopadhyay et al., in press, Pediatric Blood and Cancer 2014) [105–110].

Chemotherapy is usually initiated for radiological and/or symptomatic progression. Over the last few decades, many protocols using either monotherapy or poly-chemotherapy have been tried for PLGG, as shown in Table 3. Platinum-based chemotherapy such as carboplatin [111–113], cisplatin [114], oxaliplatin [115], iproplatin [116] alone or in combination with vincristine [117–124] or etoposide (VP16) [125] has been widely utilized and evaluated. The combination of vincristine and carboplatin is commonly used as first-line therapy, with 5-year overall and progression-free survival rates of 86 to 97% and 39 to 61% (Table 3). Carboplatin hypersensitivity is the most frequent adverse event [126–128], which can be effectively managed with pre-medication [35]. Ototoxicity is another issue that is important to monitor during treatment with platinum compounds. A combination of thioguanine, procarbazine, lomustine, and vincristine (TPCV) is another well-established chemotherapy regimen for progressive PLGG [129–131]. A prospective randomized clinical trial comparing outcomes of vincristine/carboplatin versus TPCV revealed that treatment with TPCV had a trend towards superior 5-year event-free survival (EFS) compared to vincristine/carboplatin (52% vs 39%, respectively), although this did not reach statistical significance [100]. However, the potential long-term morbidity associated with alkylating agents such as infertility and increased risk of secondary malignancy has led most oncologists to use vincristine/carboplatin as a first-line therapy over TPCV. Hematologic dyscrasias are other potential complications, especially of alkylating agents.

Alkylating agents have also been tested in combination with tamoxifen [132] or vinblastine [133] as well as in polychemotherapy regimens with other agents including procarbazine, cyclophosphamide, lomustine, vincristine, VP16 or 5-fluorouracil [134–137]. Monotherapy using temozolomide [138–141], vinblastine [142–144] or cyclophosphamide [145] has been used in progressive PLGGs with variable results in terms of outcome, depending on the ages of the children and the tumor locations enrolled in the studies.

Other protocols including vincristine/VP16 [146] or vincristine/carmustine [147] associated with intrathecal injection of methotrexate have shown 50–70% tumor control (defined as radiologic response or stable disease) in progressive PLGGs. Other chemotherapy regimens tested include vincristine alone [148], vincristine in combination with actinomycin [149], high dose ifosfamide [150], high dose cyclophosphamide [151], bleomycin [152], topotecan [153], idarubicin [154] or lenalidomide [155].

The anti-VEGF agent bevacizumab has recently been evaluated in combination with irinotecan for PLGG disease progression [156–158]. A recent phase II study which included 35 recurrent PLGGs reported at 2-year PFS of 47.8% using this treatment strategy [158]. Bevacizumab is generally well tolerated, however, patients need close monitoring for the development of hypertension or proteinuria and there are concerns for premature ovarian failure.

Radiation therapy was once standard-of-care for PLGG, however its use has decreased in PLGGs with increased awareness of its devastating long-term morbidities including cognitive deficits, increased risk of secondary high-grade malignancies, vasculopathy, endocrinopathy,

and effects on growth [159–161,214,215]. Given the excellent overall survival of children with PLGG and the numerous available chemotherapy regimens, the use of radiation therapy for PLGG is generally avoided to minimize long-term and irreversible morbidity, and is used for those in whom disease control cannot be achieved with either surgery or chemotherapy (including targeted therapies). Several protocols using conformal external beam radiotherapy at doses between 50 and 59 Gy have been reported in the treatment of non-operable or progressive PLGGs with 5-year PFS ranging from 74% to 88% [120,162–164]. Over the last decade, through the advances in radiotherapy techniques, significant progress has been made in minimizing scatter doses to normal brain. These techniques include stereotactic conformational external radiotherapy [165–167], gamma-knife stereotactic radiotherapy techniques [168–170] and proton beam radiotherapy [171,172].

While numerous treatment options for PLGG patients are available, all of these current approaches have acute and/or long-term toxicity,

have frequent recurrences and are based on non-tumor specific mechanisms of action. With the development of new molecular technologies, the opportunity to dissect the molecular basis of PLGGs might assist in the improved classification of these lesions. More importantly, the identification of specific pathways also provides for the potential institution of tumor specific targeted therapy.

## 8. Genomic alterations in pediatric low-grade gliomas

### 8.1. General genomic features

Recent advances in high-throughput genetic sequencing and gene expression profiling have shed important insights into the genomic alterations of PLGGs [173]. Table 4 summarizes the major mutations and chromosomal rearrangements that have been described in different cohorts of PLGGs. One important limitation to these studies is the lack of

**Table 3**

Summary of the different chemotherapy strategies evaluated in PLGGs. CBP: carboplatin, VCR: vincristine, VP16: etoposide, CPP: cyclophosphamide, PC: procarbazine, CisP: cisplatin, 5-FU: 5-fluorouracil, TMZ: temozolomide, TPDCV: five-drug regimen consisting of 6-thioguanine, procarbazine, dibromodulcitol, 1-(2-chloro-ethyl)-3-cyclohexyl-1-nitrosourea (CCNU), and vincristine, TPCV: thioguanine, procarbazine, lomustine, and vincristine, BCNU: carmustine, MTX-IT: intrathecal injection of methotrexate, CR: complete response, PR: partial response, MR/SD: minor response/stable disease, PD: progressive disease, OS: overall survival, PFS: progression free survival.

| Regimen course         | Reference | Study length | Number of patients | Eligibility |                        | CR (%)   | Response |           | PD (%) | OS   |     | PFS  |    |
|------------------------|-----------|--------------|--------------------|-------------|------------------------|----------|----------|-----------|--------|------|-----|------|----|
|                        |           |              |                    | First line  | Recurrence/progression |          | PR (%)   | MR/SD (%) |        | Year | %   | Year | %  |
| CBP-VCR                | [117]     | NA           | 60                 | Yes         | Yes                    | 2        | 37       | 50        | 11     | NA   |     | NA   |    |
|                        | [118]     | 1989–1993    | 78                 | Yes         | Yes                    | 5        | 28       | 60        | 6      | 3    | 97  | 3    | 68 |
|                        | [119]     | NA           | 9                  | Yes         | No                     | 0        | 55       | 45        | 0      | NA   |     | NA   |    |
|                        | [120]     | 1996–2004    | 123                | Yes         | No                     | 2        | 6        | 76        | 7      | 5    | 97  | 5    | 61 |
|                        | [121]     | 1996–2006    | 16                 | Yes         | Yes                    | 6        | 50       | 38        | 6      | NA   |     | NA   |    |
|                        | [100]     | 1997–2000    | 137                | Yes         | Yes                    | CR/PR:35 | 32       | 33        | 5      | 86   |     | 5    | 39 |
| CBP/VP16               | [135]     | NA           | 10                 | Yes         | Yes                    | 20       | 10       | 70        | 0      | NA   |     | NA   |    |
| CPP/VCR                |           |              |                    |             |                        |          |          |           |        |      |     |      |    |
| Lomustine/PC/VCR       |           |              |                    |             |                        |          |          |           |        |      |     |      |    |
| PC/CBP                 | [134]     | 1990–1998    | 85                 | No          | Yes                    | 0        | 42       | 45        | 13     | 5    | 89  | 5    | 34 |
| VP16/CisP              |           |              |                    |             |                        |          |          |           |        |      |     |      |    |
| VCR/CCP                |           |              |                    |             |                        |          |          |           |        |      |     |      |    |
| CBP/VP16               | [125]     | NA           | 13                 | Yes         | No                     | 8        | 0        | 70        | 22     | NA   |     | NA   |    |
| CBP/tamoxifene         | [132]     | NA           | 13                 | Yes         | No                     | 0        | 15       | 69        | 15     | 3    | 69  | 3    | 47 |
| CBP/vinblastine        | [133]     | 2006–2008    | 26                 | Yes         | Yes                    | 0        | 5        | 81        | 14     | NA   |     | NA   |    |
| CBP or iproplatin      | [116]     | 1986–1990    | 12                 | Yes         | Yes                    | 0        | 0        | 75        | 25     | NA   |     | NA   |    |
| CSP/VCR                | [123]     | 1991–2000    | 34                 | Yes         | No                     | 3        | 32       | 65        | 0      | 3    | 100 | 3    | 78 |
|                        | [124]     | 2001–2007    | 37                 | Yes         | No                     | 0        | 47       | 20        | 33     | 3    | 97  | 3    | 65 |
| CBP                    | [111]     | NA           | 6                  | No          | Yes                    | 0        | 0        | 100       | 0      | NA   |     | NA   |    |
|                        | [112]     | 1992–1996    | 12                 | No          | Yes                    | 0        | 33       | 50        | 17     | 3    | 83  | NA   |    |
|                        | [113]     | 1993–2000    | 81                 | No          | Yes                    | 2        | 21       | 62        | 15     | 3    | 84  | 3    | 64 |
|                        | [114]     | 1992–2007    | 16                 | No          | Yes                    | 0        | 25       | 31        | 44     | 5    | 94  | 5    | 56 |
| CisP                   | [115]     | 2004–2006    | 9                  | No          | Yes                    | 0        | 0        | 38        | 62     | NA   |     | NA   |    |
| Oxaliplatin            | [122]     | 1992–2008    | 15                 | No          | Yes                    | 7        | 53       | 40        | 0      | NA   |     | NA   |    |
| CisP/VCR               | [146]     | NA           | 20                 | Yes         | Yes                    | 0        | 0        | 71        | 29     | NA   |     | NA   |    |
| VP 16–VCR              | [136]     | 1999–2004    | 13                 | No          | Yes                    | 8        | 38       | 23        | 31     | 6    | 100 | 6    | 67 |
| VCR/VP16/CCP/5-FU      | [138]     | 1998–1999    | 22                 | No          | Yes                    | 0        | 5        | 95        | 0      | NA   |     | NA   |    |
| TMZ                    | [139]     | 1999–2005    | 30                 | No          | Yes                    | 0        | 10       | 43        | 47     | 4    | 71  | 4    | 17 |
|                        | [140]     | 1999–2005    | 13                 | No          | Yes                    | 15       | 23       | 23        | 38     | NA   |     | 3    | 57 |
|                        | [141]     | 2000–2006    | 28                 | No          | Yes                    | NA       | NA       | NA        | NA     | 2    | 71  | NA   |    |
| TPDCV                  | [130]     | 1984–1992    | 42                 | Yes         | Yes                    | 0        | 36       | 59        | 5      | 5    | 78  | NA   |    |
|                        | [131]     | 1984–1992    | 33                 | Yes         | Yes                    | 0        | NA       | NA        | 76     | 15   | 71  | 15   | 23 |
| TPCV                   | [129]     | NA           | 10                 | No          | Yes                    | NA       | NA       | 78        | NA     | NA   |     | NA   |    |
|                        | [100]     | 1997–2000    | 137                | Yes         | Yes                    | CR/PR:30 | 36       | 34        | 5      | 87   |     | 5    | 52 |
| BCNU/VCR/MTX-IT        | [147]     | NA           | 6                  | NA          | NA                     | NA       | NA       | 50        | NA     | NA   |     | NA   |    |
| Vinblastine            | [142]     | NA           | 9                  | No          | Yes                    | 11       | 56       | 22        | 11     | NA   |     | NA   |    |
|                        | [143]     | 2002–2009    | 51                 | No          | Yes                    | 2        | 34       | 38        | 26     | 5    | 93  | 5    | 43 |
| CPP                    | [145]     | 1996–1997    | 15                 | No          | Yes                    | 7        | 0        | 57        | 36     | NA   |     | NA   |    |
| CBP/VCR                | [137]     | 1985–2009    | 38                 | No          | Yes                    | NA       | NA       | NA        | NA     | 5    | 86  | 5    | 37 |
| VCR/VP16               |           |              |                    |             |                        |          |          |           |        |      |     |      |    |
| TPCV                   |           |              |                    |             |                        |          |          |           |        |      |     |      |    |
| Vinblastine            |           |              |                    |             |                        |          |          |           |        |      |     |      |    |
| Bevacizumab/irinotecan | [156]     | 2006–2008    | 10                 | No          | Yes                    | 11       | 44       | 45        | 0      | NA   |     | NA   |    |
|                        | [157]     | 2007–2010    | 11                 | No          | Yes                    | 0        | 63       | 0         | 37     | NA   |     | NA   |    |
| Nimotuzumab            | [265]     | 2005–2007    | 4                  | No          | Yes                    | 0        | 0        | 50        | 50     | NA   |     | NA   |    |
| Erlotinib/rapamycin    | [262]     | 2007–2010    | 21                 | No          | Yes                    | 0        | 6        | 35        | 59     | NA   |     | NA   |    |
| Everolimus             | [263]     | 2009–2010    | 28                 | No          | Yes                    | 0        | 75       | 25        | 0      | NA   |     | NA   |    |

sufficient tumor tissue from rarer subtypes of PLGGs such as tectal gliomas, thalamic and optic pathway tumors.

A striking finding of PLGGs is the low number of genetic alterations present in the tumors. Early cytogenetic studies revealed almost normal diploid karyotypes across multiple subtypes of PLGGs [174–176]. The most frequent recurrent chromosomal alteration identified was a gain of chromosome 7, especially in PAs [174,177–179]. Other chromosomal structural abnormalities included gains of chromosomes 4, 5, 6, 8, and 11 and deletion of 17p in a subset of PAs, inversion in chromosome 8, and loss of chromosome 1q [174,177–185].

Genetic alterations in pediatric LGGs differ from adult LGGs. Concomitant deletion of chromosome 1p and 19q is one of the most frequent recurrent genetic alterations in adult oligodendrogliomas, aiding in diagnosis as well as serving as a favorable prognostic marker [186,187]. In contrast, concomitant deletion of chromosomes 1p and 19q is rare in children with oligodendrogliomas [188,189], and does not confer similar chemosensitivity when present [190]. Similarly, mutations in TP53, a tumor suppressor gene that codes for a nuclear phosphoprotein and regulates cell arrest, apoptosis, and genetic stability, are frequently found in adult but rarely in pediatric LGGs [191–196]. IDH1 and IDH2 mutations are also rarely observed in PLGGs while they are frequent in adults. In a recent study examining IDH1 and IDH2 in 445 CNS tumors and 494 non-CNS tumors, IDH1/2 mutations were described to occur with a frequency of more than 70% in adult patients across a variety of glial tumors including low-grade astrocytomas, anaplastic astrocytomas, oligodendrogliomas and oligoastrocytomas and secondary glioblastomas derived from the lower-grade gliomas [197]. In contrast, IDH1/2 mutations are rare in children, although when found in adolescent patients they may be a harbinger of the adult form of the disease, meriting concordant treatment recommendations [198,199].

## 8.2. NF1

The increased risk of LGGs in children with NF1 was one of the first clues that dysregulation of the mitogen-activated protein kinase (MAPK) pathway may be important in the pathogenesis of PLGGs. NF1 encodes neurofibromin, which is ubiquitously expressed at variable levels in different tissue types during development. Structurally, neurofibromin contains a central domain homologous to Ras-GTPase-activating (Ras-GAP) proteins and acts as a negative regulator of the Ras–Raf–MEK–ERK pathway [200]. In neurofibromatosis, NF1 mutations produce a loss of function of neurofibromin that leads to the constitutive activation of the Ras pathway and results in the proliferation of astrocytes [35], among other phenotypes. Thus, MAPK pathway activation has long been known to contribute to the pathogenesis of LGGs in NF1 patients [201]. In addition, constitutive expression of MEK1 causes an increase in astrocytic proliferation.

## 8.3. BRAF duplication–fusions

Genetic rearrangements of the oncogene BRAF are the most common genomic alterations found in sporadic PLGGs. Early studies utilizing comparative genomic hybridization (CGH) identified a gain of the specific chromosomal region 7q34 containing the BRAF locus as the most frequent copy number alteration in PLGGs [35], involving 50–100% of pediatric PAs [202–204]. The BRAF duplication is found more frequently in cerebellar and hypothalamic–chiasmatic tumors [204].

The 7q34 gain has been characterized to represent a duplication of BRAF with a tandem insertion in the KIAA1549 gene [35]. This BRAF duplication results in the activation of the downstream effectors of the MAPK pathway, MEK and ERK [205,206]. Subsequently, variants of the fusion transcript involving BRAF gene have been described, involving not only KIAA1549 but also other fusion partners, SRGAP3, FAM131B, MACF1, RNF130, CLCN6, MKRN1 and GNAI1 (Table 5) [207–212]. RAF1, which encodes a protein that leads to

the stabilization and activation of BRAF, has also been described to harbor gene fusions with SRGAP3 and QK1, leading to the constitutive activation of MAPK pathway [207,209,211]. These BRAF rearrangements tend to occur frequently in cerebellar lesions. Strikingly, all of the fusion protein variants are characterized by loss of the N-terminal inhibitory domains of BRAF, resulting in constitutive activation of the BRAF kinase and downstream activation of MAPK and its effectors, MEK and ERK.

Although the BRAF fusion protein has been shown to result in a tandem duplication of the BRAF locus, further studies are necessary to explain the precise mechanism by which the fusions contribute to the formation of tumor and the specific role of KIAA1549 and SRGAP3 segments within the BRAF fusion transcripts. One recent study reported that regions flanking the breakpoints of the RAF gene fusion are enriched with microhomologous sequences. This has led to the hypothesis that tandem duplications of the RAF gene might be generated by microhomology-mediated break-induced replication [213]. In vitro evaluation of the effect of the BRAF fusion protein has suggested that this protein has oncogenic properties and is able to activate the MAPK pathway. The short form of KIAA1549–BRAF fusion induces anchorage-independent growth in multiple cell lines [209,214]. Furthermore, pharmacologic inhibition of MEK1/2 in short-term cultured PLGG cell lines significantly diminishes cell proliferation [205], supporting a role of the MAPK pathway in promoting proliferation. Taken together, BRAF and RAF1 fusion transcripts, leading to constitutive activation of MAPK pathway, may play a crucial role in the pathogenesis of sporadic PAs and may also present potential therapeutic targets for PLGGs.

## 8.4. BRAF V600E and other less frequent mutations

Another frequent genomic alteration in PLGGs is the BRAF V600E mutation [167], which also results in deregulation of the MAPK pathway [35]. This mutation has been described in other cancer subtypes, including melanoma [215], colorectal cancer [216], leukemia [217], and high-grade gliomas [218]. BRAF is one of the most mutated genes in cancer [219]. The BRAF V600E point mutation occurs most commonly in PXAs, GGs, DAs, and PMAs [194,207,211,212,220–223] and is only rarely detected in PAs [224]. Thus BRAF duplications and V600E point mutation are almost always mutually exclusive. The BRAF V600E alteration confers constitutive BRAF kinase activation, and transforms NIH3T3 fibroblasts in vitro [209]. Other rare forms of small amino-acid insertions in BRAF have been identified in PAs [212]. The BRAF V600E mutation has been shown to promote transformation of human neural stem cells, followed by senescence [225]. However, it remains unclear whether this recurrent alteration is sufficient to drive the development of PAs.

## 8.5. Other mutations and rearrangements involving the MAPK pathway

Recent landmark sequencing projects including large cohorts of PLGGs identified recurrent genomic alterations in fibroblast growth factor receptor type 1 (FGFR1) [211,212]. FGFR1 genomic alterations have also been described in breast cancer, lung cancer, and glioblastomas. FGFR1 point mutations (N546K and K656E) were found in 5% of supra-tentorial PAs. Both mutations have been described to transform cells in vitro. In 2% of cases, FGFR1 mutations were associated with the presence of a PTPN11 mutation, another downstream effector of FGFR1 [212]. In the same study, one PA possessed a tandem duplication of FGFR1. Importantly, gene expression analysis revealed that FGF2, a ligand of FGFR1, was significantly over-expressed in PAs compared to other astrocytic tumors, suggesting that the FGF/FGFR pathway alteration plays an important role in tumorigenesis of PLGGs. Additionally, FGFR1 mutations and duplication of its tyrosine kinase domain have also been described in PAs, DAs, and DNTs [211].

Alterations of other MAPK members have also been described in PLGG. These include genomic alterations affecting the kinase domain

of neurotrophic tyrosine kinase type 2 (*NTRK2*), which have been described in pediatric PAs [212]. Finally, *KRAS* activating mutations have also been described in 3–5% of sporadic PAs [207,211,212,226,227] (Table 2).

#### 8.6. PI3K and RTK signaling

After the MAPK pathway, the other most frequently altered pathways in PLGGs include the phosphatidylinositol 3-kinase (PI3K)/AKT/

**Table 4**

Summary of all the major mutations described in PLGGs.

| Reference | Number of tumors analyzed | Mutation                                        | Histology |
|-----------|---------------------------|-------------------------------------------------|-----------|
| [226]     | 21                        | <i>KRAS</i>                                     | 5% PA     |
| [227]     | 25                        | <i>KRAS</i>                                     | 4% LGA    |
| [214]     | 44                        | <i>KIAA</i> – <i>BRAF</i> dup (3 fusion types)  | 66% PA    |
| [209]     | 44                        | <i>SRGAP3</i> – <i>RAF1</i> dup                 | 7% PA     |
|           |                           | <i>BRAF</i> V600E                               | 2% PA     |
| [204]     | 36                        | <i>BRAF</i> V600E                               | 20% GG    |
| [207]     | 50                        | <i>KIAA</i> – <i>BRAF</i> dup (6 fusion types)  | 94% PA    |
|           |                           |                                                 | 9% DA     |
|           |                           |                                                 | 22% PM    |
|           |                           | <i>SRGAP3</i> – <i>RAF1</i> dup                 | 3% PM     |
|           |                           | <i>BRAF</i> V600E                               | 9% DA     |
|           |                           |                                                 | 100% PXA  |
|           |                           | <i>KRAS</i>                                     | 3% PA     |
| [206]     | 28                        | <i>KIAA</i> – <i>BRAF</i> dup                   | 77% PA    |
|           |                           |                                                 | 50% DA    |
| [194]     | 117                       | <i>BRAF</i> V600E                               | 57% GG    |
|           |                           |                                                 | 23% NOS   |
|           |                           |                                                 | 2% PA     |
|           |                           | <i>MYC</i>                                      | 2% PA     |
|           |                           |                                                 | 7% GG     |
|           |                           | <i>PIK3CA</i>                                   | 2% PA     |
|           |                           |                                                 | 2% NOS    |
|           |                           | <i>CUBN</i>                                     | 4% PA     |
|           |                           | <i>CTNNB1</i>                                   | 2% PA     |
|           |                           | <i>TP53</i> + <i>PKHD1</i>                      | 2% NOS    |
|           |                           | <i>PDGFRA</i>                                   | 2% NOS    |
| [126]     | 79                        | <i>KIAA</i> – <i>BRAF</i> dup (3 fusion types)  | 60% PA    |
| [221]     | 27                        | <i>BRAF</i> V600E                               | 25% PXA   |
|           |                           |                                                 | 50% GG    |
| [223]     | 133                       | <i>BRAF</i> V600E                               | 9% PA     |
|           |                           |                                                 | 69% PXA   |
|           |                           |                                                 | 13% GG    |
| [222]     | 11                        | <i>BRAF</i> V600E                               | 64% PXA   |
| [208]     | 106                       | <i>KIAA</i> – <i>BRAF</i> dupl (5 fusion types) | 60% PA    |
|           |                           |                                                 | 24% NOS   |
|           |                           |                                                 | 36% GN    |
|           |                           |                                                 | 33% PMA   |
| [199]     | 24                        | <i>IDH1</i> mutation                            | 1 OA      |
| [240]     | 45                        | <i>KIAA</i> – <i>BRAF</i> dup                   | 22% GG    |
|           |                           |                                                 | 10% NOS   |
|           |                           | <i>BRAF</i> V600E                               | 75% GG    |
|           |                           |                                                 | 71% NOS   |
|           |                           |                                                 | 36% DA    |
|           |                           | <i>MYBL1</i> rearrangement                      | 28% DA    |
| [211]     | 148                       | <i>KIAA</i> – <i>BRAF</i> dup                   | 76% PA    |
|           |                           |                                                 | 11% GG    |
|           |                           | <i>BRAF</i> – <i>MACF1</i> dup                  | 11% GG    |
|           |                           | <i>RAF</i> fusions                              | 2% PA     |
|           |                           | <i>NF1</i> mutation                             | 2% PA     |
|           |                           |                                                 | 3% DA     |
|           |                           | <i>V600E</i> mutation                           | 5.5% PA   |
|           |                           |                                                 | 70% PXA   |
|           |                           |                                                 | 33% GG    |
|           |                           |                                                 | 12% DA    |
|           |                           | <i>FGFR1</i> duplication (TDK)                  | 24% DA    |
|           |                           |                                                 | 3% PA     |
|           |                           |                                                 | 100% DNT  |
|           |                           | <i>FGFR1</i> – <i>TACC1</i> translocation       | 1% PA     |
|           |                           |                                                 | 9% DA     |
|           |                           | <i>FGFR1</i> mutation                           | 2% PA     |
|           |                           |                                                 | 3% DA     |
|           |                           | <i>KRAS</i> mutation                            | 1% PA     |
|           |                           |                                                 | 3% DA     |
|           |                           | <i>MYB</i> / <i>MYBL1</i> rearrangements        | 21% DA    |
|           |                           |                                                 | 100% AG   |
|           |                           | <i>IDH1</i> mutation                            | 3% DA     |
|           |                           | <i>H3F3A</i> mutation                           | 9% DA     |
|           |                           | <i>NTRK2</i> fusion– <i>NAV1</i>                | 3% DA     |
| [212]     | 96 PA                     | <i>KIAA</i> – <i>BRAF</i> dup                   | 70%       |

**Table 4** (continued)

| Reference | Number of tumors analyzed | Mutation                                                                 | Histology |
|-----------|---------------------------|--------------------------------------------------------------------------|-----------|
|           |                           | BRAF other rearrangements<br>(-FAM131B, -RNF130, -CLCN6, -MKRN1, -GNAI1) | 5.5%      |
|           |                           | BRAF ins599T                                                             | 1%        |
|           |                           | BRAF p.R506 insVLR                                                       | 1%        |
|           |                           | V600E mutation                                                           | 4%        |
|           |                           | KRAS point mutations                                                     | 2%        |
|           |                           | NTRK2 fusions (QKI or NACC2)                                             | 3%        |
|           |                           | FGFR1 mutations                                                          | 5%        |
|           |                           | FGFR1 tandem duplication                                                 | 1%        |
|           |                           | PTPN11 mutation                                                          | 2%        |
|           |                           | H3F3A mutation                                                           | 1%        |

mammalian target of rapamycin (mTOR) pathway, the epidermal growth factor receptor (EGFR) pathway, sonic hedgehog (SHH) signaling, and the vascular endothelial growth factor (VEGF) signaling pathway.

PI3K is an intracellular protein that is recruited to the cell membrane after stimulation of a transmembrane growth receptor such as EGFR or platelet derived growth factor receptor A (PDGFRA – which also signals along the Ras–Raf–MEK–MAPK pathway), resulting in the activation of downstream effectors, such as AKT and mTOR, to induce cell proliferation and inhibition of apoptosis. As initially suggested by early studies of tuberous sclerosis, the activation of mTOR through mutations of its upstream inhibitor results in increased predisposition for PLGGs, in particular the SEGA subtype. In a series of PLGG, 44% of tumors were demonstrated to have evidence of PI3K/Akt/mTOR pathway activation [35]. Over-expression of the BRAF-fusion transcript in neural stem cells results in the activation of mTOR pathway, leading to the formation of glioma-like lesions and further supports the cross communication between these two pathways [228]. Additionally, the deregulation of Rheb and further mTOR activity in TS patients is another important insight for the role of MAPK pathway in PLGGs as mTOR pathway is connected to the MAPK pathway. In contrast, MEK1/2 knockdown in mice results in the absence of glial cell differentiation and proliferation [229].

The activation of the EGFR pathway has been shown in a small series of PLGGs. Comparative genomic hybridization and fluorescent in situ hybridization (FISH) studies of six disseminated PLGGs demonstrated EGFR amplification, while none was observed in a cohort of localized tumors. This led to a speculation that deregulation of the EGFR pathway may play a role in the pathogenesis of disseminated PLGGs [230]. Additionally, rare mutations of PDGFRA have been reported in PAs, GGs, and LGG–NOS tumors [194].

**Table 5**

Summary of the different fusion types of BRAF and RAF1 described in PLGGs.

|                                     | Reference |
|-------------------------------------|-----------|
| KIAA–BRAF duplication–translocation | [214,209] |
| KIAA Ex 15–BRAF Ex 9                | [207]     |
| KIAA Ex 16–BRAF Ex 11               | [206]     |
| KIAA Ex 16–BRAF Ex 9                | [126]     |
| KIAA Ex 15–BRAF Ex 11               | [208]     |
| KIAA Ex 17–BRAF Ex 10               | [208]     |
| KIAA Ex 16–BRAF Ex 10               | [259]     |
| RAF1 duplication–translocation      |           |
| SRGAP3 Ex 11–RAF1 Ex8               | [207]     |
| SRGAP3 Ex 12–RAF1 Ex10              | [209]     |
| SRGAP3–RAF1 QK1–RAF1                | [211]     |
| Other fusion types                  |           |
| FAM131 B–BRAF                       | [210]     |
|                                     | [212]     |
| MACF1–BRAF                          | [211]     |
| RNF130 Ex 3–BRAF Ex 9               | [212]     |
| CLCN6–BRAF (intrachromosomal)       |           |
| MKRN1–BRAF                          |           |
| GNAI1–BRAF                          |           |

Although the sonic hedgehog pathway is most commonly associated with tumorigenesis of medulloblastoma and high-grade gliomas [231,232], a recent study suggests that this pathway could play a role in a subset of pediatric PAs via the over-activity of *PTCH* [233]. In this series of 20 pediatric PAs, 45% of tumors demonstrated over-expression of *PTCH* mRNA. Interestingly, a significant inverse correlation between *PTCH* expression level and patient age suggests that the SHH pathway is more frequently activated in young patients.

Finally, the potential role of angiogenesis is highlighted through studies involving the VEGF pathway, one of the major signaling pathways in cancer biology, contributing to neovascularization which is essential for tumor growth [35]. Comparative analysis of vessel architecture in 59 pediatric PAs and adult high-grade gliomas showed that vessel immaturity and instability are present in both tumor types [234]. Another study of 17 pediatric PAs demonstrated immunohistochemical reactivity for activated VEGF receptors. However, further validation studies are necessary to confirm altered VEGF signaling in pediatric PAs.

### 8.7. Transcription factors

Genomic alterations affecting key transcription factors have been described in PLGGs. These include *MYB* amplification in DAs and focal deletions of *MYB* in AGs [235]. *MYB* is an oncogene that is mutated or altered in T-ALL [236,237], breast cancer, pancreatic cancer, and CNS tumors, including primitive neuroectodermal tumors and medulloblastoma [238,239]. In PLGGs, *MYB* expression has been shown to be up-regulated in a proportion of diffuse LGGs (60%) and PAs (41%). Its role in the normal development of the CNS and tumorigenesis remains unknown.

More recently, a novel recurrent genetic rearrangement involving another member of the *MYB* transcription factor family, *MYBL1*, was identified in a cohort of grade II DAs and AGs [211,240]. Importantly, this specific duplication–truncation of *MYBL1* has demonstrated tumorigenic properties in vitro.

### 8.8. Epigenetic analysis of pediatric low-grade gliomas

Aberrant epigenetic regulation has been increasingly described in human cancers and has become a major focus in a number of pediatric cancers [241]. Epigenetic regulation of the genome can be defined as heritable modifications in gene expression that do not directly affect the DNA sequence [242]. Epigenetic modifications include multiple mechanisms affecting the chemical properties of DNA, histones, or other proteins involved in DNA packaging [243]. The frequency of alterations in epigenetic modifiers in cancer has been shown in multiple cancer types including hematologic tumors [244,245], Wilm's tumors [246], retinoblastoma [247], neuroblastoma, thyroid carcinoma, hepatocellular carcinoma, sarcoma [248], and brain tumors such as medulloblastoma [249] and atypical teratoid rhabdoid tumors (ATRTs) with *SMARCB1* mutations [250,251].

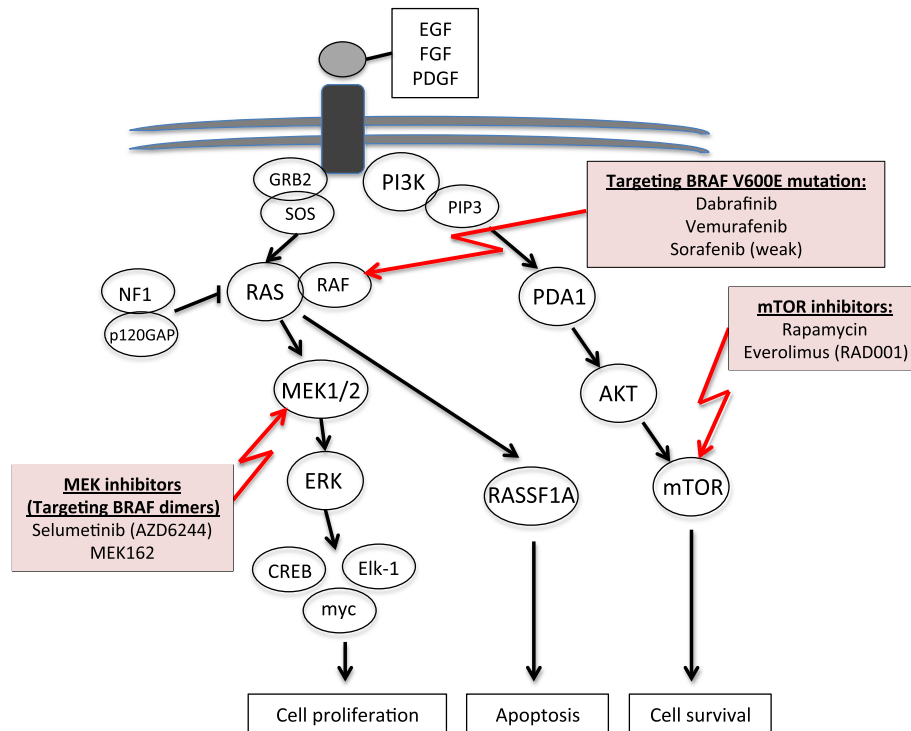

Fig. 3. Targeted therapies currently in evaluation for PLGG treatment.

The evidence that epigenetics is a major factor in pediatric glioma biology is extremely strong. Direct mutations in the chromatin modifier H3F3A have been described in pediatric GBMs [252] as well as DAs and PAs [211,212]. This suggests that dysregulation of chromatin remodeling effectors is also acting with genomic alterations in the tumorigenesis of a subset of PLGGs. Other genomic alterations include HIPK2 genomic gains and increased mRNA expression level in a subset of sporadic PAs arising from the cerebellum [202,253] and BCR gene rearrangement in one PMA [254].

The role of epigenetic dysregulation of tumor suppressor gene expression has been described in multiple adult LGGs. Several lines of evidence also support a role of epigenetics in PLGGs. First, the spectrum and frequency of mutations in PLGGs is limited, compared to adult tumors [240,250]. Moreover, most of these mutations are not oncogenic independently. Recent *in vivo* studies suggest that *BRAF* alterations in gliomas are not sufficient to induce tumor formation. Additionally, the natural history of PLGGs suggests regulation in addition to somatic DNA mutations that controls PLGG tumor behavior. PLGGs appear to enter growth arrest after the teenage years, which are unlikely to be driven by somatic changes. These mechanisms remain to be characterized in PLGGs. Thus, epigenetic profiling of PLGGs presents great potential to further the understanding of the pathophysiology underlying these heterogenic and poorly understood tumors.

### 8.9. Prognostic implications

Recently attempts have been made to correlate specific genomic alterations to clinical outcome with controversial results. A multivariate analysis of 146 patients reported that the presence of KIAA1549-*BRAF* fusion protein was the most significant favorable prognostic factor in pediatric PAs following subtotal resection [255]. Another study including 106 PLGGs, most of which were sporadic PAs, showed no statistical superior progression-free survival rates among tumors with the *BRAF*-duplication compared to the wild-type tumors [208]. The observation that *BRAF* duplicated tumors behave differently than the others remains an open question, especially with the recent discovery of new *BRAF* fusion types that might have biased the previous studies. Further larger

and controlled or prospective analyses are needed to address this question. It has been hypothesized that improved outcome in PAs conferred by the *BRAF* duplication may be due to oncogene-induced senescence (OIS), which occurs through the activation of p16Ink4a pathway [256]. OIS is a mechanism of tumor suppression that has been implicated in other cancer subtypes [257]. In contrast, p16 deletion has been identified as a negative prognosticator in 198 PLGG [258]. This remains to be further validated. Similarly, a recent study performed on GGs has showed that the presence of the V600E point mutation was associated with significant lower recurrence-free survival [259]. The recent discovery of other genomic alterations such as *FGFR1* mutations will also enlarge the field of exploration between clinical outcome and biology.

### 8.10. Towards new therapeutic approaches

Our recent increase in understanding the genomic alterations of PLGGs has expanded standard therapeutic approaches into targeted therapies. The identification of frequent and recurrent alterations of *BRAF* resulting in MAPK pathway activation across many PLGGs offers great potential as a therapeutic target. There are currently three drugs, which target various members of the MAPK pathway undergoing evaluation for a potential role in PLGG treatment (Fig. 3). The first two agents, vemurafenib and dabrafenib are *BRAF* inhibitors currently in early phase clinical trials for PLGGs that harbor the *BRAF*V600E mutation. The *BRAF* inhibitor sorafenib is another commercially available albeit a weak *BRAF* inhibitor. Based on the known MAPK feedback loops that regulate *BRAF* inhibition, patients with the V600E mutation, which signal as monomers, should be very sensitive to *BRAF* inhibitors. By contrast, when these same compounds are used to down-regulate *BRAF* dimers, they cause a paradoxical amplification in signaling due to these feedback loops and thus would be expected to stimulate tumor growth rather than inhibit it [260,261]. Treating PLGG patients with *BRAF* inhibitors should therefore not be undertaken until the tumor has been profiled and the appropriate targets identified. The second group, MEK1/2 inhibitor, which prevents the feedback inhibitory loop that results from *BRAF* targeted agents as discussed above, is currently being evaluated in early phase clinical trials for PLGGs with

the *BRAF* duplication. The third group include the mTOR inhibitors rapamycin and everolimus which have also been used in PLGGs. Rapamycin has also been used in combination with erlotinib, an anti-EGFR agent, in a cohort of 21 progressive PLGGs, with limited clinical benefit with only 6% partial response (PR) and 35% residual disease/stable disease (RD/SD) [262]. Single-drug therapy using everolimus, an mTOR targeted agent, has recently been successfully used in the treatment of pediatric subependymal giant-cell astrocytomas in TSC and is now approved for this indication [263,264].

EGFR pathway activation in a subset of PLGG has also brought insights to evaluate anti-EGFR targeted agents in those tumors. A pilot study using nimotuzumab in 4 PLGGs reported partial responses [265]. The recent discovery of FGFR1 alterations in PAs and other PLGG subtypes represents another potential target in the treatment of those tumors. Preclinical and early phase trials using a FGFR1 targeted agent, dovitinib (TKI258) in FGFR1 amplified breast cancer models has already shown antitumor activity [266]. Functional validation in PLGG models or in early clinical trials is needed to support the role of these genomic alterations in PLGG tumorigenesis.

Although the identification of genomic alterations represents a major milestone in the biology of PLGGs, many unanswered questions remain. Further investigation is needed to unveil the mechanisms that govern the unique clinical course of PLGGs, notably their lack of malignant transformation and quiescence after attaining adulthood. In addition to genomic alterations, epigenetic mechanisms, which vary with development, may potentially influence the growth of PLGGs. One major caveat to move forward is the lack of relevant preclinical model.

## 9. Conclusions

Low-grade gliomas, the most common brain tumor of childhood, encompass a heterogeneous group of WHO grade I and II tumors. Although they are associated with excellent overall survival rates, children can suffer morbidity from both the tumor and therapy. The striking predominance of the RAS/RAF/MAPK pathway alteration in PLGG tumorigenesis may help redefine traditional histopathological classifications and also represents exciting new avenues for the development of novel targeted therapies. Many unanswered questions remain regarding the biology of these tumors. Further analysis of the interplay between genetic, epigenetic alterations, and clinical behavior across a larger number of PLGGs will hopefully fill some of these remaining gaps.

## Funding sources

Pediatric Low-Grade Astrocytoma Foundation (GB, PB, RB, LR, RAS, CS and MWK), Stop&Shop Pediatric Brain Tumor Program (PB and MWK), Andrysiak Fund for LGG (MWK), Nuovo-Soldati Foundation (GB), Philippe Foundation (GB), Friends of DFCI (GB and PB), Team Jack Foundation (PB, CS and MWK), the Mill Foundation for Kids (MWK), the Sontag Foundation (RB), Gray Matters Foundation (RB), NIH P01CA142536 (RAS), NIH P01NS047572 (CS), INCA grant PHRC 2008 (JG), L'Etoile de Martin (JG).

## References

- C.H. Rickert, W. Paulus, Epidemiology of central nervous system tumors in childhood and adolescence based on the new WHO classification, *Childs Nerv. Syst.* 17 (2001) 503–511.
- S.H. Orkin, F.D. T.A. Look, S. Lux, D. Ginsburg, D. Nathan, *Oncology of Infancy and Childhood*, Elsevier, Philadelphia, 2009.
- D.N. Louis, H. Ohgaki, O.D. Wiestler, et al., The 2007 WHO classification of tumours of the central nervous system, *Acta Neuropathol.* 114 (2007) 97–109.
- A.S.R. Gajjar, R. Heideman, J.J. Jenkins, A. Walter, Y. Li, J.W. Langston, M. Muhlbauer, J.M. Boyett, L.E. Kun, Low-grade astrocytoma: a decade of experience at St. Jude Children's Research Hospital, *J. Clin. Oncol.* 15 (1997) 2792–2799.
- I.S.I. Qaddoumi, A. Broniscer, Pediatric low-grade gliomas and the need for new options for therapy: why and how? *Cancer Biol. Ther.* 8 (2009) 4–10.
- T.A. Dolecek, J.M. Propp, N.E. Stroup, C. Kruchko, CBTRUS statistical report: primary brain and central nervous system tumors diagnosed in the United States in 2005–2009, *Neuro. Oncol.* 14 (Suppl. 5) (2012) v1–v49.
- S.K. Machen, R.A. Prayson, Cyclin D1 and MIB-1 immunohistochemistry in pilocytic astrocytomas: a study of 48 cases, *Hum. Pathol.* 29 (1998) 1511–1516.
- R.A. Prayson, K. Khajavi, Y.G. Comair, Cortical architectural abnormalities and MIB1 immunoreactivity in gangliogliomas: a study of 60 patients with intracranial tumors, *J. Neuropathol. Exp. Neurol.* 54 (1995) 513–520.
- R.A. Prayson, H.H. Morris, M.L. Estes, Y.G. Comair, Dysembryoplastic neuroepithelial tumor: a clinicopathologic and immunohistochemical study of 11 tumors including MIB1 immunoreactivity, *Clin. Neuropathol.* 15 (1996) 47–53.
- A.L. Johannessen, S.H. Torp, The clinical value of Ki-67/MIB-1 labeling index in human astrocytomas, *Pathol. Oncol. Res.* 12 (2006) 143–147.
- L. Neder, B.O. Colli, H.R. Machado, C.G. Carloti Jr., A.C. Santos, L. Chimelli, MIB-1 labeling index in astrocytic tumors – a clinicopathologic study, *Clin. Neuropathol.* 23 (2004) 262–270.
- K.B.A. Roessler, H. Jeza, A. Ba-Salamah, I. Slavic, T. Czech, H. Budka, Proliferative activity as measured by MIB-1 labeling index and long-term outcome of cerebellar juvenile pilocytic astrocytomas, *J. Neurooncol.* 58 (2002) 141–146.
- F. Kayaselcuk, S. Zorludemir, D. Gumurduhu, H. Zeren, T. Erman, PCNA and Ki-67 in central nervous system tumors: correlation with the histological type and grade, *J. Neurooncol.* 57 (2002) 115–121.
- A. Paixao Becker, R.S. de Oliveira, F.P. Saggioro, L. Neder, L.M. Chimelli, H.R. Machado, In pursuit of prognostic factors in children with pilocytic astrocytomas, *Childs Nerv. Syst.* 26 (2010) 19–28.
- D.C.G.L. Bowers, P. Kapur, J.S. Reisch, A.F. Mulne, K.N. Shapiro, R.D. Elterman, N.J. Winick, L.R. Margraf, Study of the MIB-1 labeling index as a predictor of tumor progression in pilocytic astrocytomas in children and adolescents, *J. Clin. Oncol.* 21 (2003) 2968–2973.
- G.L. Margraf LR, Y. Butt, N. Raghunathan, D.C. Bowers, Proliferative and metabolic markers in incompletely excised pediatric pilocytic astrocytomas – an assessment of 3 new variables in predicting clinical outcome, *Neuro. Oncol.* 13 (2011) 767–774.
- T.J. Cummings, J.M. Provenzale, S.B. Hunter, et al., Gliomas of the optic nerve: histological, immunohistochemical (MIB-1 and p53), and MRI analysis, *Acta Neuropathol.* 99 (2000) 563–570.
- C. Faria, J. Miguens, J.L. Antunes, et al., Genetic alterations in a papillary glioneuronal tumor, *J. Neurosurg. Pediatr.* 1 (2008) 99–102.
- T. Czech, I. Slavic, M. Aichholzer, et al., Proliferative activity as measured by MIB-1 labeling index and long-term outcome of visual pathway astrocytomas in children, *J. Neurooncol.* 42 (1999) 143–150.
- C.M.K.J. Dirven, J.J. Mooij, W.M. Molenaar, The proliferative potential of the pilocytic astrocytoma: the relation between MIB-1 labeling and clinical and neuro-radiological follow-up, *J. Neurooncol.* 37 (1998) 9–16.
- J.N. Tung, T.Y. Tsao, C.J. Tai, K.T. Yeh, Y.W. Cheng, M.C. Jiang, Distribution of lysosome-associated membrane proteins-1 and -2, and cathepsin D in eosinophilic granular bodies: possible relationship to cyst development in pilocytic astrocytomas, *J. Int. Med. Res.* 38 (2010) 1354–1364.
- M. Berhouma, H. Jemel, N. Kchir, Calcified pilocytic astrocytoma of the medulla mimicking a brainstem “stone”, *Pathologica* 100 (2008) 408–410.
- H.Y.S. Takei, K.K. Wong, V. Mehta, M. Chintagumpala, R.C. Dauser, C.C. Lau, A.M. Adesina, Expression of oligodendroglial differentiation markers in pilocytic astrocytomas identifies two clinical subsets and shows a significant correlation with proliferation index and progression free survival, *J. Neurooncol.* 86 (2008) 183–190.
- J.J.R.D. Otero, S. Vandenberg, OLIG2 is differentially expressed in pediatric astrocytic and in ependymal neoplasms, *J. Neurooncol.* 104 (2011) 423–438.
- Y.S.A. Tanaka, S. Ishiuchi, Y. Nakazato, Diversity of glial cell components in pilocytic astrocytoma, *Neuropathology* 28 (4) (Aug. 2008) 399–407.
- K.L. Ligon, E. Huillard, S. Mehta, et al., Olig2-regulated lineage-restricted pathway controls replication competence in neural stem cells and malignant glioma, *Neuron* 53 (2007) 503–517.
- F. Gullotta, F. Schindler, R. Schmutzler, A. Weeks-Seifert, GFAP in brain tumor diagnosis: possibilities and limitations, *Pathol. Res. Pract.* 180 (1985) 54–60.
- S. Pfister, O. Witt, Pediatric gliomas, *Recent Results Cancer Res.* 171 (2009) 67–81.
- J. Zentner, H.K. Wolf, B. Ostertun, et al., Gangliogliomas: clinical, radiological, and histopathological findings in 51 patients, *J. Neurol. Neurosurg. Psychiatry* 57 (1994) 1497–1502.
- J.Y. Park, Y.L. Suh, J. Han, Dysembryoplastic neuroepithelial tumor. Features distinguishing it from oligodendroglioma on cytologic squash preparations, *Acta Cytol.* 47 (2003) 624–629.
- A. Lellouch-Tubiana, N. Bodaert, M. Bourgeois, et al., Angiocentric neuroepithelial tumor (ANET): a new epilepsy-related clinicopathological entity with distinctive MRI, *Brain Pathol.* 15 (2005) 281–286.
- A.M. Buccoliero, F. Castiglione, D.R. Degl'Innocenti, et al., Angiocentric glioma: clinical, morphological, immunohistochemical and molecular features in three pediatric cases, *Clin. Neuropathol.* 32 (2013) 107–113.
- J.A. Forbes, B.C. Mobley, T.M. O'Lynn, et al., Pediatric cerebellar pilomyxoid-spectrum astrocytomas, *J. Neurosurg. Pediatr.* 8 (2011) 90–96.
- V.J. Amatya, R. Akazawa, Y. Sumimoto, Y. Takeshima, K. Inai, Clinicopathological and immunohistochemical features of three pilomyxoid astrocytomas: comparative study with 11 pilocytic astrocytomas, *Pathol. Int.* 59 (2009) 80–85.
- H.D.N.I. Hemmati, J.A. Lazareff, M. Masterman-Smith, D.H. Geschwind, M. Bronner-Fraser, H.I. Kornblum, Cancerous stem cells can arise from pediatric brain tumors, *Proc. Natl. Acad. Sci. U. S. A.* 100 (2003) 15178–15183.

- [36] CBTRUS, CBTRUS Statistical Report: Primary Brain and Central Nervous System Tumors Diagnosed in the United States in 2004–2008, 2012.
- [37] W.A. Bleyer, Epidemiologic impact of children with brain tumors, *Childs Nerv. Syst.* 15 (1999) 758–763.
- [38] L. Bauchet, V. Rigau, H. Mathieu-Daude, et al., Clinical epidemiology for childhood primary central nervous system tumors, *J. Neurooncol.* 92 (2009) 87–98.
- [39] P. Kaatsch, C.H. Rickert, J. Kuhl, J. Schuz, J. Michaelis, Population-based epidemiologic data on brain tumors in German children, *Cancer* 92 (2001) 3155–3164.
- [40] H. Radner, I. Blumcke, G. Reifenberger, O.D. Wiestler, The new WHO classification of tumors of the nervous system 2000. Pathology and genetics, *Pathology* 23 (2002) 260–283.
- [41] B.A. Kohler, E. Ward, B.J. McCarthy, et al., Annual report to the nation on the status of cancer, 1975–2007, featuring tumors of the brain and other nervous system, *J. Natl. Cancer Inst.* 103 (2011) 714–736.
- [42] F. Gjerris, N. Ageler, S.E. Borgesen, et al., Epidemiology and prognosis in children treated for intracranial tumours in Denmark 1960–1984, *Childs Nerv. Syst.* 14 (1998) 302–311.
- [43] R.S. Pinho, S. Andreoni, N.S. Silva, et al., Pediatric central nervous system tumors: a single-center experience from 1989 to 2009, *J. Pediatr. Hematol. Oncol.* 33 (2011) 605–609.
- [44] H. Duffau, L. Capelle, Preferential brain locations of low-grade gliomas, *Cancer* 100 (2004) 2622–2626.
- [45] A.J. Sievert, M.J. Fisher, Pediatric low-grade gliomas, *J. Child Neurol.* 24 (2009) 1397–1408.
- [46] C.R. Freeman, J.P. Farmer, J. Montes, Low-grade astrocytomas in children: evolving management strategies, *Int. J. Radiat. Oncol. Biol. Phys.* 41 (1998) 979–987.
- [47] S. Rosemberg, D. Fujiwara, Epidemiology of pediatric tumors of the nervous system according to the WHO 2000 classification: a report of 1195 cases from a single institution, *Childs Nerv. Syst.* 21 (2005) 940–944.
- [48] O. Peters, A.K. Gnekow, D. Rating, J.E. Wolff, Impact of location on outcome in children with low-grade oligodendroglioma, *Pediatr. Blood Cancer* 43 (2004) 250–256.
- [49] C. Luyken, I. Blumcke, R. Fimmers, H. Urbach, O.D. Wiestler, J. Schramm, Supratentorial gangliogliomas: histopathologic grading and tumor recurrence in 184 patients with a median follow-up of 8 years, *Cancer* 101 (2004) 146–155.
- [50] C. Fernandez, D. Figarella-Branger, N. Girard, et al., Pilocytic astrocytomas in children: prognostic factors – a retrospective study of 80 cases, *Neurosurgery* 53 (2003) 544–553 (discussion 54–5).
- [51] K. Scheinemann, U. Bartels, A. Huang, et al., Survival and functional outcome of childhood spinal cord low-grade gliomas. Clinical article, *J. Neurosurg. Pediatr.* 4 (2009) 254–261.
- [52] P.L. Robertson, J.C. Allen, I.R. Abbott, D.C. Miller, J. Fidel, F.J. Epstein, Cervicomedullary tumors in children: a distinct subset of brainstem gliomas, *Neurology* 44 (1994) 1798–1803.
- [53] F.J. Rodriguez, A. Perry, D.H. Gutmann, et al., Gliomas in neurofibromatosis type 1: a clinicopathologic study of 100 patients, *J. Neuropathol. Exp. Neurol.* 67 (2008) 240–249.
- [54] J.S. Guillamo, A. Creange, C. Kalifa, et al., Prognostic factors of CNS tumours in Neurofibromatosis 1 (NF1): a retrospective study of 104 patients, *Brain* 126 (2003) 152–160.
- [55] B.R. Korf, Malignancy in neurofibromatosis type 1, *Oncologist* 5 (2000) 477–485.
- [56] P. Hernaiz Driever, S. von Hornstein, T. Pietsch, et al., Natural history and management of low-grade glioma in NF-1 children, *J. Neurooncol.* 100 (2010) 199–207.
- [57] R. Listernick, D.N. Louis, R.J. Packer, D.H. Gutmann, Optic pathway gliomas in children with neurofibromatosis 1: consensus statement from the NF1 Optic Pathway Glioma Task Force, *Ann. Neurol.* 41 (1997) 143–149.
- [58] M.A. Blazo, R.A. Lewis, M.M. Chintagumpala, M. Frazier, C. McCluggage, S.E. Plon, Outcomes of systematic screening for optic pathway tumors in children with neurofibromatosis type 1, *Am. J. Med. Genet. A* 127A (2004) 224–229.
- [59] T. Al-Saleem, L.L. Wessner, B.W. Scheithauer, et al., Malignant tumors of the kidney, brain, and soft tissues in children and young adults with the tuberous sclerosis complex, *Cancer* 83 (1998) 2208–2216.
- [60] T. Hirose, B.W. Scheithauer, M.B. Lopes, et al., Tuber and subependymal giant cell astrocytoma associated with tuberous sclerosis: an immunohistochemical, ultrastructural, and immunoelectron and microscopic study, *Acta Neuropathol.* 90 (1995) 387–399.
- [61] M. van Slegtenhorst, R. de Hoogt, C. Hermans, et al., Identification of the tuberous sclerosis gene TSC1 on chromosome 9q34, *Science* 277 (1997) 805–808.
- [62] B. Bilginer, F. Narin, K.K. Oguz, S. Uzun, F. Soylemezoglu, N. Akalan, Benign cerebellar pilocytic astrocytomas in children, *Turk. Neurosurg.* 21 (2011) 22–26.
- [63] M. Gelabert-Gonzalez, J.M. Amo, A. Arcos Algaba, et al., Intracranial gangliogliomas. A review of a series of 20 patients, *Neurologia* 26 (2011) 405–415.
- [64] R.A. Prayson, Tumours arising in the setting of paediatric chronic epilepsy, *Pathology* 42 (2010) 426–431.
- [65] G.A. Alexiou, M. Varela, G. Sfakianos, N. Prodromou, Benign lesions accompanied by intractable epilepsy in children, *J. Child Neurol.* 24 (2009) 697–700.
- [66] M. De Rose, M. Luzzi, R. Trignani, et al., Cingulate epilepsy in a child with a low-grade glioma, *Childs Nerv. Syst.* 25 (2009) 1507–1511.
- [67] R. Gaggero, A. Consales, F. Fazzini, et al., Epilepsy associated with supratentorial brain tumors under 3 years of life, *Epilepsy Res.* 87 (2009) 184–189.
- [68] J. Huber, P. Sovinz, H. Lackner, M. Mokry, H. Eder, C. Urban, Diencephalic syndrome: a frequently delayed diagnosis in failure to thrive, *Klin. Padiatr.* 219 (2007) 91–94.
- [69] S. Waga, T. Shimizu, M. Sakakura, Diencephalic syndrome of emaciation (Russell's syndrome), *Surg. Neurol.* 17 (1982) 141–146.
- [70] G. Perilongo, C. Carollo, L. Salvati, et al., Diencephalic syndrome and disseminated juvenile pilocytic astrocytomas of the hypothalamic–optic chiasm region, *Cancer* 80 (1997) 142–146.
- [71] E. Czyzyk, S. Jozwiak, M. Roszkowski, R.A. Schwartz, Optic pathway gliomas in children with and without neurofibromatosis 1, *J. Child Neurol.* 18 (2003) 471–478.
- [72] P.I. Rondinelli, C.A. Osorio, M.P. Cohen, P.E. Novaes, Unusual dissemination patterns of low-grade astrocytomas in childhood, *Arq. Neuro Psiquiatr.* 66 (2008) 45–49.
- [73] L.A. Civitello, R.J. Packer, L.B. Rorke, K. Siegel, L.N. Sutton, L. Schut, Leptomeningeal dissemination of low-grade gliomas in childhood, *Neurology* 38 (1988) 562–566.
- [74] G. Perilongo, M.L. Garre, F. Giangaspero, Low-grade gliomas and leptomeningeal dissemination: a poorly understood phenomenon, *Childs Nerv. Syst.* 19 (2003) 197–203.
- [75] J.S.J. Hukin, H. Cohen, L. Velasquez, D. Zagzag, J. Allen, Leptomeningeal dissemination at diagnosis of pediatric low-grade neuroepithelial tumors, *NeuroOncol.* 5 (2003) 188–196.
- [76] A. Mazloom, J.C. Hodges, B.S. Teh, M. Chintagumpala, A.C. Paulino, Outcome of patients with pilocytic astrocytoma and leptomeningeal dissemination, *Int. J. Radiat. Oncol. Biol. Phys.* 84 (2012) 350–354.
- [77] S. von Hornstein, R.D. Kortmann, T. Pietsch, et al., Impact of chemotherapy on disseminated low-grade glioma in children and adolescents: report from the HIT-LGG 1996 trial, *Pediatr. Blood Cancer* 56 (2011) 1046–1054.
- [78] L. Porto, M. Kieslich, K. Franz, et al., Spectroscopy of untreated pilocytic astrocytomas: do children and adults share some metabolic features in addition to their morphologic similarities? *Childs Nerv. Syst.* 26 (2010) 801–806.
- [79] J.A.H.J. Strong, M.T. Brown, J.F. Debatin, H.S. Friedman, W.J. Oakes, R. Tien, Pilocytic astrocytoma: correlation between the initial imaging features and clinical aggressiveness, *AJR Am. J. Roentgenol.* 161 (1993) 369–372.
- [80] Y.Y. Lee, P. Van Tassel, J.M. Bruner, R.P. Moser, J.C. Share, Juvenile pilocytic astrocytomas: CT and MR characteristics, *AJR Am. J. Roentgenol.* 152 (1989) 1263–1270.
- [81] H.S. Seo, J.H. Kim, D.H. Lee, et al., Nonenhancing intramedullary astrocytomas and other MR imaging features: a retrospective study and systematic review, *AJNR Am. J. Neuroradiol.* 31 (2010) 498–503.
- [82] R.J. Komotar, B.E. Zacharia, M.E. Sughrie, et al., Magnetic resonance imaging characteristics of pilomyxoid astrocytoma, *Neur. Res.* 30 (2008) 945–951.
- [83] S.C. Chang, P.H. Lai, W.L. Chen, et al., Diffusion-weighted MRI features of brain abscess and cystic or necrotic brain tumors: comparison with conventional MRI, *Clin. Imaging* 26 (2002) 227–236.
- [84] P.G. Fisher, T. Tihan, P.T. Goldthwaite, et al., Outcome analysis of childhood low-grade astrocytomas, *Pediatr. Blood Cancer* 51 (2008) 245–250.
- [85] G. Perilongo, P. Moras, C. Carollo, et al., Spontaneous partial regression of low-grade glioma in children with neurofibromatosis-1: a real possibility, *J. Child Neurol.* 14 (1999) 352–356.
- [86] W.M.J.S. Rozen, P.A. Lo, Spontaneous regression of low-grade gliomas in pediatric patients without neurofibromatosis, *Pediatr. Neurosurg.* 44 (2008) 324–328.
- [87] R.S. Gunny, R.D. Hayward, K.P. Phipps, B.N. Harding, D.E. Saunders, Spontaneous regression of residual low-grade cerebellar pilocytic astrocytomas in children, *Pediatr. Radiol.* 35 (2005) 1086–1091.
- [88] S.M. Schmandt, R.J. Packer, L.G. Vezina, J. Jane, Spontaneous regression of low-grade astrocytomas in childhood, *Pediatr. Neurosurg.* 32 (2000) 132–136.
- [89] J.C. Kernan, M.A. Horgan, J.H. Piatt, A. D'Agostino, Spontaneous involution of a diencephalic astrocytoma, *Pediatr. Neurosurg.* 29 (1998) 149–153.
- [90] L. Kornreich, S. Blaser, M. Schwarz, et al., Optic pathway glioma: correlation of imaging findings with the presence of neurofibromatosis, *AJNR Am. J. Neuroradiol.* 22 (2001) 1963–1969.
- [91] I.F. Pollack, B. Shultz, J.J. Mulvihill, The management of brainstem gliomas in patients with neurofibromatosis 1, *Neurology* 46 (1996) 1652–1660.
- [92] J.M. Milstein, J.R. Geyer, M.S. Berger, W.A. Bleyer, Favorable prognosis for brainstem gliomas in neurofibromatosis, *J. Neurooncol.* 7 (1989) 367–371.
- [93] T. Stokland, J.F. Liu, J.W. Ironside, et al., A multivariate analysis of factors determining tumor progression in childhood low-grade glioma: a population-based cohort study (CCLG CNS9702), *Neuro Oncol.* 12 (2010) 1257–1268.
- [94] I.F. Pollack, D. Claassen, Q. al-Shoub, J.E. Janosky, M. Deutsch, Low-grade gliomas of the cerebral hemispheres in children: an analysis of 71 cases, *J. Neurosurg.* 82 (1995) 536–547.
- [95] M. Fouladi, D.L. Hunt, I.F. Pollack, et al., Outcome of children with centrally reviewed low-grade gliomas treated with chemotherapy with or without radiotherapy on Children's Cancer Group High-grade Glioma Study CCG-945, *Cancer* 98 (2003) 1243–1252.
- [96] D.W. Smoots, J.R. Geyer, D.M. Lieberman, M.S. Berger, Predicting disease progression in childhood cerebellar astrocytoma, *Childs Nerv. Syst.* 14 (1998) 636–648.
- [97] M.G.L. El Khatab, L. Margraf, K. Koral, F. Nejat, D. Swift, B. Weprin, D.C. Bowers, Predictors of tumor progression among children with gangliogliomas. Clinical article, *J. Neurosurg. Pediatr.* 3 (2009) 461–466.
- [98] D.C. Bowers, A.F. Mulne, B. Weprin, D.A. Bruce, K. Shapiro, L.R. Margraf, Prognostic factors in children and adolescents with low-grade oligodendrogliomas, *Pediatr. Neurosurg.* 37 (2002) 57–63.
- [99] E. Opocher, L.C. Kremer, L. Da Dalt, et al., Prognostic factors for progression of childhood optic pathway glioma: a systematic review, *Eur. J. Cancer* 42 (2006) 1807–1816.
- [100] J.L. Ater, T. Zhou, E. Holmes, et al., Randomized study of two chemotherapy regimens for treatment of low-grade glioma in young children: a report from the Children's Oncology Group, *J. Clin. Oncol.* 30 (2012) 2641–2647.
- [101] C.F.G.S. Parsa, Juvenile pilocytic astrocytomas do not undergo spontaneous malignant transformation: grounds for designation as hamartomas, *Br. J. Ophthalmol.* 92 (2008) 40–46.
- [102] G.K. Zoeller, C.D. Brathwaite, D.I. Sandberg, Malignant transformation of an optic pathway glioma without prior radiation therapy, *J. Neurosurg. Pediatr.* 5 (2010) 507–510.
- [103] E. Unal, Y. Koksal, O. Cimen, Y. Paksoy, L. Tavli, Malignant glioblastomatous transformation of a low-grade glioma in a child, *Childs Nerv. Syst.* 24 (2008) 1385–1389.

- [104] I. Qaddoumi, I. Sultan, A. Gajjar, Outcome and prognostic features in pediatric gliomas: a review of 6212 cases from the Surveillance, Epidemiology, and End Results database, *Cancer* 115 (2009) 5761–5770.
- [105] J.H. Wisoff, R.A. Sanford, L.A. Heier, et al., Primary neurosurgery for pediatric low-grade gliomas: a prospective multi-institutional study from the Children's Oncology Group, *Neurosurgery* 68 (2011) 1548–1554 (discussion 54–5).
- [106] M.E.H. Benesch, P. Sovinz, J. Raith, H. Lackner, A. Moser, C. Urban, Residual or recurrent cerebellar low-grade glioma in children after tumor resection: is re-treatment needed? A single center experience from 1983 to 2003, *Pediatr. Neurosurg.* 42 (2006) 159–164.
- [107] E.R. Laws Jr., W.F. Taylor, M.B. Clifton, H. Okazaki, Neurosurgical management of low-grade astrocytoma of the cerebral hemispheres, *J. Neurosurg.* 61 (1984) 665–673.
- [108] S. Uliel-Sibony, U. Kramer, I. Fried, A. Fattal-Valevski, S. Constantini, Pediatric temporal low-grade glial tumors: epilepsy outcome following resection in 48 children, *Childs Nerv. Syst.* 27 (2011) 1413–1418.
- [109] C. Teo, T.L. Siu, Radical resection of focal brainstem gliomas: is it worth doing? *Childs Nerv. Syst.* 24 (2008) 1307–1314.
- [110] R.C.N.M. Ramina, Y.B. Fernandes, G. Borges, D.C. Honorato, W.O. Arruda, Intracranial low grade astrocytomas: is surgical removal an alternative treatment? Long-term outcome of eight cases, *Arq. Neuro Psiquiatr.* 63 (2005) 40–45.
- [111] A. Moghrabi, H.S. Friedman, P.C. Burger, R. Tien, W.J. Oakes, Carboplatin treatment of progressive optic pathway gliomas to delay radiotherapy, *J. Neurosurg.* 79 (1993) 223–227.
- [112] V.M. Aquino, D.W. Fort, B.A. Kamen, Carboplatin for the treatment of children with newly diagnosed optic chiasm gliomas: a phase II study, *J. Neurooncol.* 41 (1999) 255–259.
- [113] S. Gururangan, C.M. Cavazos, D. Ashley, et al., Phase II study of carboplatin in children with progressive low-grade gliomas, *J. Clin. Oncol.* 20 (2002) 2951–2958.
- [114] T.R. Hsu, T.T. Wong, F.C. Chang, et al., Responsiveness of progressive optic pathway tumors to cisplatin-based chemotherapy in children, *Childs Nerv. Syst.* 24 (2008) 1457–1461.
- [115] O. Beatty III, S. Berg, S. Blaney, et al., A phase II trial and pharmacokinetic study of oxaliplatin in children with refractory solid tumors: a Children's Oncology Group study, *Pediatr. Blood Cancer* 55 (2010) 440–445.
- [116] H.S. Friedman, J.P. Krischer, P. Burger, et al., Treatment of children with progressive or recurrent brain tumors with carboplatin or iproplatin: a Pediatric Oncology Group randomized phase II study, *J. Clin. Oncol.* 10 (1992) 249–256.
- [117] R.J. Packer, B. Lange, J. Ater, et al., Carboplatin and vincristine for recurrent and newly diagnosed low-grade gliomas of childhood, *J. Clin. Oncol.* 11 (1993) 850–856.
- [118] R.J. Packer, J. Ater, J. Allen, et al., Carboplatin and vincristine chemotherapy for children with newly diagnosed progressive low-grade gliomas, *J. Neurosurg.* 86 (1997) 747–754.
- [119] P. Demareel, N. de Ruyter, I. Casteels, M. Renard, A. Uytendaele, S. van Gool, Visual pathway glioma in children treated with chemotherapy, *Eur. J. Paediatr. Neurol.* 6 (2002) 207–212.
- [120] A.K.K.R. Gnekow, T. Pietsch, A. Emser, Low grade chiasmatic-hypothalamic glioma-carboplatin and vincristine chemotherapy effectively defers radiotherapy within a comprehensive treatment strategy – report from the multicenter treatment study for children and adolescents with a low grade glioma – HIT-LGG 1996 – of the Society of Pediatric Oncology and Hematology (GPOH), *Klin. Padiatr.* 216 (2004) 331–342.
- [121] M. Ronghe, D. Hargrave, U. Bartels, et al., Vincristine and carboplatin chemotherapy for unresectable and/or recurrent low-grade astrocytoma of the brainstem, *Pediatr. Blood Cancer* 55 (2010) 471–477.
- [122] Y. Sawamura, Y. Kamoshima, T. Kato, T. Tajima, J. Tsubaki, Chemotherapy with cisplatin and vincristine for optic pathway/hypothalamic astrocytoma in young children, *Jpn. J. Clin. Oncol.* 39 (2009) 277–283.
- [123] M. Massimino, F. Spreafico, G. Cefalo, et al., High response rate to cisplatin/etoposide regimen in childhood low-grade glioma, *J. Clin. Oncol.* 20 (2002) 4209–4216.
- [124] M. Massimino, F. Spreafico, D. Riva, et al., A lower-dose, lower-toxicity cisplatin-etoposide regimen for childhood progressive low-grade glioma, *J. Neurooncol.* 100 (2010) 65–71.
- [125] M.A.S.A. Castello, A. Padula, G. Varrasso, E. Properzi, G. Trasimeni, P. Operamolla, G.F. Gualdi, A. Clerico, Does chemotherapy have a role in low-grade astrocytoma management? A report of 13 cases, *Med. Pediatr. Oncol.* 25 (1995) 102–108.
- [126] D.Y. Yu, G.V. Dahl, R.S. Shames, P.G. Fisher, Weekly dosing of carboplatin increases risk of allergy in children, *J. Pediatr. Hematol. Oncol.* 23 (2001) 349–352.
- [127] I. Lazzareschi, A. Ruggiero, R. Riccardi, G. Attina, C. Colosimo, A. Lasorella, Hypersensitivity reactions to carboplatin in children, *J. Neurooncol.* 58 (2002) 33–37.
- [128] L. Lafay-Cousin, L. Sung, A.S. Carret, et al., Carboplatin hypersensitivity reaction in pediatric patients with low-grade glioma: a Canadian Pediatric Brain Tumor Consortium experience, *Cancer* 112 (2008) 892–899.
- [129] D.L. Lancaster, J.A. Hodges, A. Michalski, Tolerance of nitrosurea-based multiagent chemotherapy regime for low-grade pediatric gliomas, *J. Neurooncol.* 63 (2003) 289–294.
- [130] M.D. Prados, M.S. Edwards, J. Rabbitt, K. Lamborn, R.L. Davis, V.A. Levin, Treatment of pediatric low-grade gliomas with a nitrosurea-based multiagent chemotherapy regimen, *J. Neurooncol.* 32 (1997) 235–241.
- [131] K.K. Mishra, S. Squire, K. Lamborn, et al., Phase II TPCDV protocol for pediatric low-grade hypothalamic/chiasmatic gliomas: 15-year update, *J. Neurooncol.* 100 (2010) 121–127.
- [132] A.W. Walter, A. Gajjar, D.A. Reardon, et al., Tamoxifen and carboplatin for children with low-grade gliomas: a pilot study at St. Jude Children's Research Hospital, *J. Pediatr. Hematol. Oncol.* 22 (2000) 247–251.
- [133] R.I. Jakacki, E. Bouffet, P.C. Adamson, et al., A phase I study of vinblastine in combination with carboplatin for children with low-grade gliomas: a Children's Oncology Group phase I consortium study, *Neuro. Oncol.* 13 (2011) 910–915.
- [134] V. Laithier, J. Grill, M.C. Le Deley, et al., Progression-free survival in children with optic pathway tumors: dependence on age and the quality of the response to chemotherapy – results of the first French prospective study for the French Society of Pediatric Oncology, *J. Clin. Oncol.* 21 (2003) 4572–4578.
- [135] C.S. Bruggers, D. Greene, A phase 2 feasibility study of sequential, dose intensive chemotherapy to treat progressive low-grade gliomas in children, *J. Pediatr. Hematol. Oncol.* 29 (2007) 602–607.
- [136] M.J. Lee, Y.S. Ra, J.B. Park, et al., Effectiveness of novel combination chemotherapy, consisting of 5-fluorouracil, vincristine, cyclophosphamide and etoposide, in the treatment of low-grade gliomas in children, *J. Neurooncol.* 80 (2006) 277–284.
- [137] K. Scheinemann, U. Bartels, E. Tsangaris, et al., Feasibility and efficacy of repeated chemotherapy for progressive pediatric low-grade gliomas, *Pediatr. Blood Cancer* 57 (1) (Jul 15 2011) 84–88.
- [138] H.S. Nicholson, C.S. Kretschmar, M. Krailo, et al., Phase 2 study of temozolomide in children and adolescents with recurrent central nervous system tumors: a report from the Children's Oncology Group, *Cancer* 110 (2007) 1542–1550.
- [139] S. Gururangan, M.J. Fisher, J.C. Allen, et al., Temozolomide in children with progressive low-grade glioma, *Neuro. Oncol.* 9 (2007) 161–168.
- [140] S.L. Khaw, L.T. Coleman, P.A. Downie, J.A. Heath, D.M. Ashley, Temozolomide in pediatric low-grade glioma, *Pediatr. Blood Cancer* 49 (2007) 808–811.
- [141] U.B.S. Bartels, A.S. Carret, B. Crooks, J. Hukin, D. Johnston, M. Silva, D. Strother, B. Wilson, S. Zelcer, D. Eisenstat, L. Sung, E. Bouffet, The use and effectiveness of temozolomide in children with central nervous system tumours: a survey from the Canadian Paediatric Brain Tumour Consortium, *Curr. Oncol.* 18 (2011) e19–e24.
- [142] L. Lafay-Cousin, S. Holm, I. Qaddoumi, et al., Weekly vinblastine in pediatric low-grade glioma patients with carboplatin allergic reaction, *Cancer* 103 (2005) 2636–2642.
- [143] E. Bouffet, R. Jakacki, S. Goldman, et al., Phase II study of weekly vinblastine in recurrent or refractory pediatric low-grade glioma, *J. Clin. Oncol.* 30 (2012) 1358–1363.
- [144] G. Singh, X.C. Wei, W. Hader, J.A. Chan, E. Bouffet, L. Lafay-Cousin, Sustained response to weekly vinblastine in 2 children with pilomyxoid astrocytoma associated with diencephalic syndrome, *J. Pediatr. Hematol. Oncol.* 35 (2) (Mar 2013) e53–e56.
- [145] R.P. Kadota, L.E. Kun, J.W. Langston, et al., Cyclophosphamide for the treatment of progressive low-grade astrocytoma: a Pediatric Oncology Group phase II study, *J. Pediatr. Hematol. Oncol.* 21 (1999) 198–202.
- [146] M.A. Pons, J.L. Finlay, R.W. Walker, D. Puccetti, R.J. Packer, M. McElwain, Chemotherapy with vincristine (VCR) and etoposide (VP-16) in children with low-grade astrocytoma, *J. Neurooncol.* 14 (1992) 151–158.
- [147] T. Sumer, A.I. Freeman, M. Cohen, A.M. Bremer, P.R. Thomas, L.F. Sinks, Chemotherapy in recurrent noncystic low-grade astrocytomas of the cerebrum in children, *J. Surg. Oncol.* 10 (1978) 45–54.
- [148] J.G. Rosenstock, A.E. Evans, L. Schut, Response to vincristine of recurrent brain tumors in children, *J. Neurosurg.* 45 (1976) 135–140.
- [149] L.N. Sutton, P.T. Molloy, H. Sernyak, et al., Long-term outcome of hypothalamic/chiasmatic astrocytomas in children treated with conservative surgery, *J. Neurosurg.* 83 (1995) 583–589.
- [150] R.L. Heideman, E.C. Douglass, J.A. Langston, et al., A phase II study of every other day high-dose ifosfamide in pediatric brain tumors: a Pediatric Oncology Group study, *J. Neurooncol.* 25 (1995) 77–84.
- [151] G. McCowage, R. Tien, R. McLendon, et al., Successful treatment of childhood pilocytic astrocytomas metastatic to the leptomeninges with high-dose cyclophosphamide, *Med. Pediatr. Oncol.* 27 (1996) 32–39.
- [152] J.A.H.M. Disabato, J.D. Strain, J.M. Fleitz, N.K. Foreman, Successful use of intracavitary bleomycin for low-grade astrocytoma tumor cyst, *Pediatr. Neurosurg.* 31 (1999) 246–250.
- [153] S.M. Blaney, P.C. Phillips, R.J. Packer, et al., Phase II evaluation of topotecan for pediatric central nervous system tumors, *Cancer* 78 (1996) 527–531.
- [154] Z.E. Dreyer, R.P. Kadota, C.F. Stewart, et al., Phase 2 study of idarubicin in pediatric brain tumors: Pediatric Oncology Group study POG 9237, *Neuro. Oncol.* 5 (2003) 261–267.
- [155] K.E. Warren, S. Goldman, I.F. Pollack, et al., Phase I trial of lenalidomide in pediatric patients with recurrent, refractory, or progressive primary CNS tumors: Pediatric Brain Tumor Consortium Study PBTC-018, *J. Clin. Oncol.* 29 (2011) 324–329.
- [156] R.J. Packer, R. Jakacki, M. Horn, et al., Objective response of multiply recurrent low-grade gliomas to bevacizumab and irinotecan, *Pediatr. Blood Cancer* 52 (2009) 791–795.
- [157] M.L. Couec, N. Andre, E. Thebaud, et al., Bevacizumab and irinotecan in children with recurrent or refractory brain tumors: toxicity and efficacy trends, *Pediatr. Blood Cancer* 59 (2012) 34–38.
- [158] S. Gururangan, J. Fangusaro, T.Y. Poussaint, et al., Efficacy of bevacizumab plus irinotecan in children with recurrent low-grade gliomas – a Pediatric Brain Tumor Consortium study, *Neuro. Oncol.* 16 (2) (Jan 2014) 310–317.
- [159] J. Grill, D. Couanet, C. Cappelli, et al., Radiation-induced cerebral vasculopathy in children with neurofibromatosis and optic pathway glioma, *Ann. Neurol.* 45 (1999) 393–396.
- [160] G.T. Armstrong, H.M. Conklin, S. Huang, et al., Survival and long-term health and cognitive outcomes after low-grade glioma, *Neuro. Oncol.* 13 (2011) 223–234.
- [161] P.B. Dirks, V. Jay, L.E. Becker, et al., Development of anaplastic changes in low-grade astrocytomas of childhood, *Neurosurgery* 34 (1994) 68–78.
- [162] T.E. Merchant, L.E. Kun, S. Wu, X. Xiong, R.A. Sanford, F.A. Boop, Phase II trial of conformal radiation therapy for pediatric low-grade glioma, *J. Clin. Oncol.* 27 (2009) 3598–3604.
- [163] T.E. Merchant, H.M. Conklin, S. Wu, R.H. Lustig, X. Xiong, Late effects of conformal radiation therapy for pediatric patients with low-grade glioma: prospective evaluation of cognitive, endocrine, and hearing deficits, *J. Clin. Oncol.* 27 (2009) 3691–3697.

- [164] T. Nishihori, H. Shirato, H. Aoyama, et al., Three-dimensional conformal radiotherapy for astrocytic tumors involving the eloquent area in children and young adults, *J. Neurooncol.* 60 (2002) 177–183.
- [165] F.H. Saran, B.G. Baumert, V.S. Khoo, et al., Stereotactically guided conformal radiotherapy for progressive low-grade gliomas of childhood, *Int. J. Radiat. Oncol. Biol. Phys.* 53 (2002) 43–51.
- [166] K.J. Marcus, L. Goumnerova, A.L. Billett, et al., Stereotactic radiotherapy for localized low-grade gliomas in children: final results of a prospective trial, *Int. J. Radiat. Oncol. Biol. Phys.* 61 (2005) 374–379.
- [167] D.S.L. Roberge, A. Olivier, E. Leblanc, E. Podgorsak, Hypofractionated stereotactic radiotherapy for low grade glioma at McGill University: long-term follow-up, *Technol. Cancer Res. Treat.* 5 (2006) 1–8.
- [168] M.A. Henderson, A.J. Fakiris, R.D. Timmerman, R.M. Worth, S.S. Lo, T.C. Witt, Gamma knife stereotactic radiosurgery for low-grade astrocytomas, *Stereotact. Funct. Neurosurg.* 87 (2009) 161–167.
- [169] L.W. Wang, C.Y. Shiao, W.Y. Chung, et al., Gamma Knife surgery for low-grade astrocytomas: evaluation of long-term outcome based on a 10-year experience, *J. Neurosurg.* 105 (Suppl.) (2006) 127–132.
- [170] Y. Kida, T. Kobayashi, Y. Mori, Gamma knife radiosurgery for low-grade astrocytomas: results of long-term follow up, *J. Neurosurg.* 93 (Suppl. 3) (2000) 42–46.
- [171] E.B. Hug, M.W. Muenster, J.O. Archambeau, et al., Conformal proton radiation therapy for pediatric low-grade astrocytomas, *Strahlenther. Onkol.* 178 (2002) 10–17.
- [172] K.A. Kuhlthau, M.B. Pulsifer, B.Y. Yeap, et al., Prospective study of health-related quality of life for children with brain tumors treated with proton radiotherapy, *J. Clin. Oncol.* 30 (2012) 2079–2086.
- [173] M. Meyerson, S. Gabriel, G. Getz, Advances in understanding cancer genomes through second-generation sequencing, *Nat. Rev. Genet.* 11 (2010) 685–696.
- [174] S.H. Bigner, R.E. McLendon, H. Fuchs, P.E. McKeever, H.S. Friedman, Chromosomal characteristics of childhood brain tumors, *Cancer Genet. Cytogenet.* 97 (1997) 125–134.
- [175] J.A. Rey, M.J. Bello, J.M. de Campos, M.E. Kusak, S. Moreno, Chromosomal composition of a series of 22 human low-grade gliomas, *Cancer Genet. Cytogenet.* 29 (1987) 223–237.
- [176] M.B. Bhattacharjee, D.D. Armstrong, H. Vogel, L.D. Cooley, Cytogenetic analysis of 120 primary pediatric brain tumors and literature review, *Cancer Genet. Cytogenet.* 97 (1997) 39–53.
- [177] C.A. Griffin, P.P. Long, B.S. Carson, H. Brem, Chromosome abnormalities in low-grade central nervous system tumors, *Cancer Genet. Cytogenet.* 60 (1992) 67–73.
- [178] E.K.D. Neumann, M.G. Norman, P. Steinbok, D.D. Cochrane, K. Goddard, Cytogenetic analysis of 109 pediatric central nervous system tumors, *Cancer Genet. Cytogenet.* 71 (1993) 40–49.
- [179] F.V. White, D.C. Anthony, E.J. Yunis, N.J. Tarbell, R.M. Scott, D.E. Schofield, Nonrandom chromosomal gains in pilocytic astrocytomas of childhood, *Hum. Pathol.* 26 (1995) 979–986.
- [180] H.G.D. Zattara-Cannoni, G. Lena, H. Dufour, M. Choux, G. Grisoli, A.M. Vagner-Capodano, Are juvenile pilocytic astrocytomas benign tumors? A cytogenetic study in 24 cases, *Cancer Genet. Cytogenet.* 104 (1998) 157–160.
- [181] P.S. Karnes, T.N. Tran, M.Y. Cui, et al., Cytogenetic analysis of 39 pediatric central nervous system tumors, *Cancer Genet. Cytogenet.* 59 (1992) 12–19.
- [182] E. Neumann, D.K. Kalousek, M.G. Norman, P. Steinbok, D.D. Cochrane, K. Goddard, Cytogenetic analysis of 109 pediatric central nervous system tumors, *Cancer Genet. Cytogenet.* 71 (1993) 40–49.
- [183] J.R. Willert, L. Daneshvar, V.C. Sheffield, P.H. Cogen, Deletion of chromosome arm 17p DNA sequences in pediatric high-grade and juvenile pilocytic astrocytomas, *Genes Chromosomes Cancer* 12 (1995) 165–172.
- [184] J.R. Sawyer, J.R. Thomas, C. Teo, Low-grade astrocytoma with a complex four-breakpoint inversion of chromosome 8 as the sole cytogenetic aberration, *Cancer Genet. Cytogenet.* 83 (1995) 168–171.
- [185] L.C. Orr, J. Fleitz, L. McGavran, J. Wyatt-Ashmead, M. Handler, N.K. Foreman, Cytogenetics in pediatric low-grade astrocytomas, *Med. Pediatr. Oncol.* 38 (2002) 173–177.
- [186] A.B. Makar, K.E. McMartin, M. Palese, T.R. Tephly, Formate assay in body fluids: application in methanol poisoning, *Biochem. Med.* 13 (1975) 117–126.
- [187] J.S.P.A. Smith, T.J. Borell, H.K. Lee, J. O'Fallon, S.M. Hosek, D. Kimmel, A. Yates, P.C. Burger, B.W. Scheithauer, R.B. Jenkins, Alterations of chromosome arms 1p and 19q as predictors of survival in oligodendrogliomas, astrocytomas, and mixed oligoastrocytomas, *J. Clin. Oncol.* 18 (2000) 636–645.
- [188] M. Nakamura, K. Shimada, E. Ishida, et al., Molecular pathogenesis of pediatric astrocytic tumors, *Neuro. Oncol.* 9 (2007) 113–123.
- [189] V.J.P. Suri, S. Agarwal, P. Pathak, M.C. Sharma, V. Sharma, S. Shukla, K. Somasundaram, A.K. Mahapatra, S.S. Kale, C. Sarkar, Molecular profile of oligodendrogliomas in young patients, *Neuro. Oncol.* 13 (2011) 1099–1106.
- [190] P.A. Kreiger, Y. Okada, S. Simon, L.B. Rorke, D.N. Louis, J.A. Golden, Losses of chromosomes 1p and 19q are rare in pediatric oligodendrogliomas, *Acta Neuropathol.* 109 (2005) 387–392.
- [191] H. Huang, Y. Okamoto, H. Yokoo, et al., Gene expression profiling and subgroup identification of oligodendrogliomas, *Oncogene* 23 (2004) 6012–6022.
- [192] I.F. Pollack, S.D. Finkelstein, J. Burnham, et al., Age and TP53 mutation frequency in childhood malignant gliomas: results in a multi-institutional cohort, *Cancer Res.* 61 (2001) 7404–7407.
- [193] N.S. Litofsky, D. Hinton, C. Raffel, The lack of a role for p53 in astrocytomas in pediatric patients, *Neurosurgery* 34 (1994) 967–972 (discussion 72–3).
- [194] L.E. MacConaill, C.D. Campbell, S.M. Kehoe, et al., Profiling critical cancer gene mutations in clinical tumor samples, *PLoS ONE* 4 (2009) e7887.
- [195] S. Patt, H. Gries, M. Giraldo, et al., p53 gene mutations in human astrocytic brain tumors including pilocytic astrocytomas, *Hum. Pathol.* 27 (1996) 586–589.
- [196] W. Paulus, D.K. Lisle, J.C. Tonn, et al., Molecular genetic alterations in pleomorphic xanthoastrocytoma, *Acta Neuropathol.* 91 (1996) 293–297.
- [197] H. Yan, D.W. Parsons, G. Jin, et al., IDH1 and IDH2 mutations in gliomas, *N. Engl. J. Med.* 360 (2009) 765–773.
- [198] T.H.Y. Miwa, H. Sasaki, T. Ezaki, K. Yoshida, T. Kawase, Single-copy gain of chromosome 1q is a negative prognostic marker in pediatric nonpendymal, nonpilocytic gliomas, *Neurosurgery* 68 (2011) 206–212.
- [199] L. Padovani, C. Colin, C. Fernandez, et al., Search for distinctive markers in DNT and cortical grade II glioma in children: same clinicopathological and molecular entities? *Curr. Top. Med. Chem.* 12 (2012) 1683–1692.
- [200] R. Ballester, D. Marchuk, M. Boguski, et al., The NF1 locus encodes a protein functionally related to mammalian GAP and yeast IRA proteins, *Cell* 63 (1990) 851–859.
- [201] S. Yunoue, H. Tokuo, K. Fukunaga, et al., Neurofibromatosis type I tumor suppressor neurofibromin regulates neuronal differentiation via its GTPase-activating protein function toward Ras, *J. Biol. Chem.* 278 (2003) 26958–26969.
- [202] H. Deshmukh, T.H. Yeh, J. Yu, et al., High-resolution, dual-platform aCGH analysis reveals frequent HIPK2 amplification and increased expression in pilocytic astrocytomas, *Oncogene* 27 (2008) 4745–4751.
- [203] A. Hoischen, M. Ehrler, J. Fassunke, et al., Comprehensive characterization of genomic aberrations in gangliogliomas by CGH, array-based CGH and interphase FISH, *Brain Pathol.* 18 (2008) 326–337.
- [204] K.A.S. Jacob, C. Sollier, D. Faury, E. Sader, A. Montpetit, D. Serre, P. Hauser, M. Garami, L. Bognar, Z. Hanzely, J.L. Montes, J. Atkinson, J.P. Farmer, E. Bouffet, C. Hawkins, U. Tabori, N. Jabado, Duplication of 7q34 is specific to juvenile pilocytic astrocytomas and a hallmark of cerebellar and optic pathway tumours, *Br. J. Cancer* 101 (2009) 722–733.
- [205] S. Pfister, W.G. Janzarik, M. Remke, et al., BRAF gene duplication constitutes a mechanism of MAPK pathway activation in low-grade astrocytomas, *J. Clin. Invest.* 118 (2008) 1739–1749.
- [206] A.J. Sievert, E.M. Jackson, X. Gai, et al., Duplication of 7q34 in pediatric low-grade astrocytomas detected by high-density single-nucleotide polymorphism-based genotype arrays results in a novel BRAF fusion gene, *Brain Pathol.* 19 (2009) 449–458.
- [207] T. Forshev, R.G. Tatevossian, A.R. Lawson, et al., Activation of the ERK/MAPK pathway: a signature genetic defect in posterior fossa pilocytic astrocytomas, *J. Pathol.* 218 (2009) 172–181.
- [208] A. Lin, F.J. Rodriguez, M.A. Karajannis, et al., BRAF alterations in primary glial and glioneuronal neoplasms of the central nervous system with identification of 2 novel KIAA1549:BRAF fusion variants, *J. Neuropathol. Exp. Neurol.* 71 (2012) 66–72.
- [209] D.T.K.S. Jones, L. Liu, D.M. Pearson, K. Ichimura, V.P. Collins, Oncogenic RAF1 rearrangement and a novel BRAF mutation as alternatives to KIAA1549:BRAF fusion in activating the MAPK pathway in pilocytic astrocytoma, *Oncogene* 28 (2009) 2119–2123.
- [210] H. Cin, C. Meyer, R. Herr, et al., Oncogenic FAM131B–BRAF fusion resulting from 7q34 deletion comprises an alternative mechanism of MAPK pathway activation in pilocytic astrocytoma, *Acta Neuropathol.* 121 (2011) 763–774.
- [211] J. Zhang, G. Wu, C.P. Miller, et al., Whole-genome sequencing identifies genetic alterations in pediatric low-grade gliomas, *Nat. Genet.* 45 (2013) 602–612.
- [212] D.T. Jones, B. Hutter, N. Jager, et al., Recurrent somatic alterations of FGFR1 and NTRK2 in pilocytic astrocytoma, *Nat. Genet.* 45 (2013) 927–932.
- [213] A.R. Lawson, G.F. Hindley, T. Forshev, et al., RAF gene fusion breakpoints in pediatric brain tumors are characterized by significant enrichment of sequence microhomology, *Genome Res.* 21 (2011) 505–514.
- [214] D.T. Jones, S. Kocalkowski, L. Liu, et al., Tandem duplication producing a novel oncogenic BRAF fusion gene defines the majority of pilocytic astrocytomas, *Cancer Res.* 68 (2008) 8673–8677.
- [215] J.L. Maldonado, J. Fridlyand, H. Patel, et al., Determinants of BRAF mutations in primary melanomas, *J. Natl. Cancer Inst.* 95 (2003) 1878–1890.
- [216] W.Q. Li, K. Kawakami, A. Ruszkiewicz, G. Bennett, J. Moore, B. Iacopetta, BRAF mutations are associated with distinctive clinical, pathological and molecular features of colorectal cancer independently of microsatellite instability status, *Mol. Cancer* 5 (2006) 2.
- [217] Y. Takahashi, J. Mori, M. Kami, BRAF mutations in hairy-cell leukemia, *N. Engl. J. Med.* 365 (2011) 960–961 (author reply 1–2).
- [218] Y.H. Yeo, N.P. Byrne, G.J. Counelis, A. Perry, Adult with cerebellar anaplastic pilocytic astrocytoma associated with BRAF V600E mutation and p16 loss, *Clin. Neuropathol.* 32 (2013) 159–164.
- [219] M.S. Lawrence, P. Stojanov, C.H. Mermel, et al., Discovery and saturation analysis of cancer genes across 21 tumour types, *Nature* 505 (7484) (Jan 23 2014) 495–501.
- [220] J.D.H.J. Schiffman, S.R. VandenBerg, P. Flaherty, M.Y. Polley, M. Yu, P.G. Fisher, D.H. Rowitch, J.M. Ford, M.S. Berger, H. Ji, D.H. Gutmann, C.D. James, Oncogenic BRAF mutation with CDKN2A inactivation is characteristic of a subset of pediatric malignant astrocytomas, *Cancer Res.* 70 (2010) 512–519.
- [221] M.J. Dougherty, M. Santi, M.S. Brose, et al., Activating mutations in BRAF characterize a spectrum of pediatric low-grade gliomas, *Neuro. Oncol.* 12 (2010) 621–630.
- [222] D. Dias-Santagata, Q. Lam, K. Vernovsky, et al., BRAF V600E mutations are common in pleomorphic xanthoastrocytoma: diagnostic and therapeutic implications, *PLoS ONE* 6 (2011) e17948.
- [223] G. Schindler, D. Capper, J. Meyer, et al., Analysis of BRAF V600E mutation in 1,320 nervous system tumors reveals high mutation frequencies in pleomorphic xanthoastrocytoma, ganglioglioma and extra-cerebellar pilocytic astrocytoma, *Acta Neuropathol.* 121 (2011) 397–405.
- [224] Craig Horbinski, M.N. Ronald L. Hagenkord, Pollack alF. Hamilton, Interplay among BRAF, p16, p53, and MIB1 in pediatric low-grade gliomas, *Neuro. Oncol.* 14 (6) (Jun 2012) 777–789.
- [225] E.H.L.K. Raabe, J.M. Kim, A. Meeker, X.G. Mao, G. Nikkhah, J. Maciaczyk, U. Kahlert, D. Jain, E. Bar, K.J. Cohen, C.G. Eberhart, BRAF activation induces transformation and

- then senescence in human neural stem cells: a pilocytic astrocytoma model, *Clin. Cancer Res.* 17 (2011) 3590–3599.
- [226] M.K. Sharma, B.A. Zehnauer, M.A. Watson, D.H. Gutmann, RAS pathway activation and an oncogenic RAS mutation in sporadic pilocytic astrocytoma, *Neurology* 65 (2005) 1335–1336.
- [227] W.G.K.C. Janzarik, N.T. Loges, H. Olbrich, C. Klein, T. Schäfer, W. Scheurlen, W. Roggendorf, C. Weiller, C. Niemeyer, R. Korinthenberg, S. Pfister, H. Omran, Further evidence for a somatic KRAS mutation in a pilocytic astrocytoma, *Neuropediatrics* 38 (2007) 61–63.
- [228] A. Kaul, Y.H. Chen, R.J. Emnett, S. Dahiya, D.H. Gutmann, Pediatric glioma-associated KIAA1549:BRAF expression regulates neuroglial cell growth in a cell type-specific and mTOR-dependent manner, *Genes Dev.* 26 (2012) 2561–2566.
- [229] X. Li, J.M. Newbern, Y. Wu, et al., MEK is a key regulator of gliogenesis in the developing brain, *Neuron* 75 (2012) 1035–1050.
- [230] U. Tabori, S. Rienstein, Y. Dromi, et al., Epidermal growth factor receptor gene amplification and expression in disseminated pediatric low-grade gliomas, *J. Neurosurg.* 103 (2005) 357–361.
- [231] D.M. Berman, S.S. Karhadkar, A.R. Hallahan, et al., Medulloblastoma growth inhibition by hedgehog pathway blockade, *Science* 297 (2002) 1559–1561.
- [232] A. Sarangi, J.G. Valadez, S. Rush, T.W. Abel, R.C. Thompson, M.K. Cooper, Targeted inhibition of the Hedgehog pathway in established malignant glioma xenografts enhances survival, *Oncogene* 28 (2009) 3468–3476.
- [233] S.Z. Rush, T.W. Abel, J.G. Valadez, M. Pearson, M.K. Cooper, Activation of the Hedgehog pathway in pilocytic astrocytomas, *Neuro. Oncol.* 12 (2010) 790–798.
- [234] M. Sie, E.S. de Bont, F.J. Scherpen, E.W. Hoving, W.F. den Dunnen, Tumour vasculature and angiogenic profile of paediatric pilocytic astrocytoma; is it much different from glioblastoma? *Neuropathol. Appl. Neurobiol.* 36 (2010) 636–647.
- [235] R.G. Tatevossian, B. Tang, J. Dalton, et al., MYB upregulation and genetic aberrations in a subset of pediatric low-grade gliomas, *Acta Neuropathol.* 120 (2010) 731–743.
- [236] E.C.W. Clappier, A. Kalota, A. Crinquette, J.M. Cayuela, W.A. Dik, A.W. Langerak, B. Montpelier, B. Nadel, P. Walrafen, O. Delattre, A. Aurias, T. Leblanc, H. Dombret, A.M. Gewirtz, A. Baruchel, F. Sigaux, J. Soulier, The C-MYB locus is involved in chromosomal translocation and genomic duplications in human T-cell acute leukemia (T-ALL), the translocation defining a new T-ALL subtype in very young children, *Blood* 110 (2007) 1251–1261.
- [237] I. Lahortiga, K. De Keersmaecker, P. Van Vlierberghe, et al., Duplication of the MYB oncogene in T cell acute lymphoblastic leukemia, *Nat. Genet.* 39 (2007) 593–595.
- [238] P. Kauraniemi, I. Hedenfalk, K. Persson, et al., MYB oncogene amplification in hereditary BRCA1 breast cancer, *Cancer Res.* 60 (2000) 5323–5328.
- [239] C. Wallrapp, M.-P.F. S. Solinas-Toldo, P. Lichter, H. Friess, M. Büchler, T. Fink, G. Adler, T.M. Gress, Characterization of a high copy number amplification at 6q24 in pancreatic cancer identifies c-myb as a candidate oncogene, *Cancer Res.* 57 (1997) 3135–3139.
- [240] L.A. Ramkissoon, P.M. Horowitz, J.M. Craig, et al., Genomic analysis of diffuse pediatric low-grade gliomas identifies recurrent oncogenic truncating rearrangements in the transcription factor MYBL1, *Proc. Natl. Acad. Sci. U. S. A.* 110 (2013) 8188–8193.
- [241] M. Rodriguez-Paredes, M. Esteller, Cancer epigenetics reaches mainstream oncology, *Nat. Med.* 17 (2011) 330–339.
- [242] A. Bird, Perceptions of epigenetics, *Nature* 447 (2007) 396–398.
- [243] F.F. Costa, Non-coding RNAs, epigenetics and complexity, *Gene* 410 (2008) 9–17.
- [244] P.G.K.S. Corn, M.M. van Noesel, M. Esteller, N. Compitello, S.B. Baylin, J.G. Herman, Transcriptional silencing of the p73 gene in acute lymphoblastic leukemia and Burkitt's lymphoma is associated with 5' CpG island methylation, *Cancer Res.* 59 (1999) 3352–3356.
- [245] S.J. Kuerbitz, J. Pahys, A. Wilson, N. Compitello, T.A. Gray, Hypermethylation of the imprinted NNAT locus occurs frequently in pediatric acute leukemia, *Carcinogenesis* 23 (2002) 559–564.
- [246] K.J. Wagner, W.N. Cooper, R.G. Grundy, et al., Frequent RASSF1A tumour suppressor gene promoter methylation in Wilms' tumour and colorectal cancer, *Oncogene* 21 (2002) 7277–7282.
- [247] K.W. Choy, C.P. Pang, K.F. To, C.B. Yu, J.S. Ng, D.S. Lam, Impaired expression and promoter hypermethylation of O6-methylguanine-DNA methyltransferase in retinoblastoma tissues, *Invest. Ophthalmol. Vis. Sci.* 43 (2002) 1344–1349.
- [248] I.H. Wong, J. Chan, J. Wong, P.K. Tam, Ubiquitous aberrant RASSF1A promoter methylation in childhood neoplasia, *Clin. Cancer Res.* 10 (2004) 994–1002.
- [249] D.T. Jones, N. Jager, M. Kool, et al., Dissecting the genomic complexity underlying medulloblastoma, *Nature* 488 (2012) 100–105.
- [250] M.W. Kieran, C.W. Roberts, S.N. Chi, et al., Absence of oncogenic canonical pathway mutations in aggressive pediatric rhabdoid tumors, *Pediatr. Blood Cancer* 59 (2012) 1155–1157.
- [251] M. Hasselblatt, S. Isken, A. Linge, et al., High-resolution genomic analysis suggests the absence of recurrent genomic alterations other than SMARCB1 aberrations in atypical teratoid/rhabdoid tumors, *Genes Chromosomes Cancer* 52 (2013) 185–190.
- [252] J. Schwartzentruber, A. Korshunov, X.Y. Liu, et al., Driver mutations in histone H3.3 and chromatin remodelling genes in paediatric glioblastoma, *Nature* 482 (2012) 226–231.
- [253] J. Yu, H. Deshmukh, R.J. Gutmann, et al., Alterations of BRAF and HIPK2 loci predominate in sporadic pilocytic astrocytoma, *Neurology* 73 (2009) 1526–1531.
- [254] B. Melendez, C. Fiano, Y. Ruano, J.L. Hernandez-Moneo, M. Mollejo, P. Martinez, BCR gene disruption in a pilomyxoid astrocytoma, *Neuropathology* 26 (2006) 442–446.
- [255] C. Hawkins, E. Walker, N. Mohamed, et al., BRAF-KIAA1549 fusion predicts better clinical outcome in pediatric low-grade astrocytoma, *Clin. Cancer Res.* 17 (2011) 4790–4798.
- [256] K. Jacob, D.A. Quang-Khuong, D.T. Jones, et al., Genetic aberrations leading to MAPK pathway activation mediate oncogene-induced senescence in sporadic pilocytic astrocytomas, *Clin. Cancer Res.* 17 (2011) 4650–4660.
- [257] J.P. Reddy, Y. Li, Oncogene-induced senescence and its role in tumor suppression, *J. Mammary Gland Biol. Neoplasia* 16 (2011) 247–256.
- [258] C.N.M. Horbinski, J.M. Hagenkord, R.L. Hamilton, I.F. Pollack, Interplay among BRAF, p16, p53, and MIB1 in pediatric low-grade gliomas, *Neuro. Oncol.* 14 (2012) 777–789.
- [259] S. Dahiya, D.H. Haydon, D. Alvarado, C.A. Gurnett, D.H. Gutmann, J.R. Leonard, BRAF(V600E) mutation is a negative prognosticator in pediatric ganglioglioma, *Acta Neuropathol.* 125 (2013) 901–910.
- [260] A.J. Sievert, S.S. Lang, K.L. Boucher, et al., Paradoxical activation and RAF inhibitor resistance of BRAF protein kinase fusions characterizing pediatric astrocytomas, *Proc. Natl. Acad. Sci. U. S. A.* 110 (2013) 5957–5962.
- [261] P.I. Poulikakos, C. Zhang, G. Bollag, K.M. Shokat, N. Rosen, RAF inhibitors transactivate RAF dimers and ERK signalling in cells with wild-type BRAF, *Nature* 464 (2010) 427–430.
- [262] M. Yalon, B. Rood, T.J. MacDonald, et al., A feasibility and efficacy study of rapamycin and erlotinib for recurrent pediatric low-grade glioma (LGG), *Pediatr. Blood Cancer* 60 (2013) 71–76.
- [263] D.A. Krueger, M.M. Care, K. Holland, et al., Everolimus for subependymal giant-cell astrocytomas in tuberous sclerosis, *N. Engl. J. Med.* 363 (2010) 1801–1811.
- [264] D.N. Franz, E. Belousova, S. Sparagana, et al., Efficacy and safety of everolimus for subependymal giant cell astrocytomas associated with tuberous sclerosis complex (EXIST-1): a multicentre, randomised, placebo-controlled phase 3 trial, *Lancet* 381 (2013) 125–132.
- [265] G. Saurez, R. Cabanas, M. Zaldivar, et al., Clinical experience with nimotuzumab in Cuban pediatric patients with brain tumors, 2005 to 2007, *MEDICC Rev.* 11 (2009) 27–33.
- [266] F. Andre, T. Bachelot, M. Campone, et al., Targeting FGFR with dovitinib (TKI258): preclinical and clinical data in breast cancer, *Clin. Cancer Res.* 19 (2013) 3693–3702.